Sexually Transmitted Diseases

Gonorrhea...
Flow of seed...



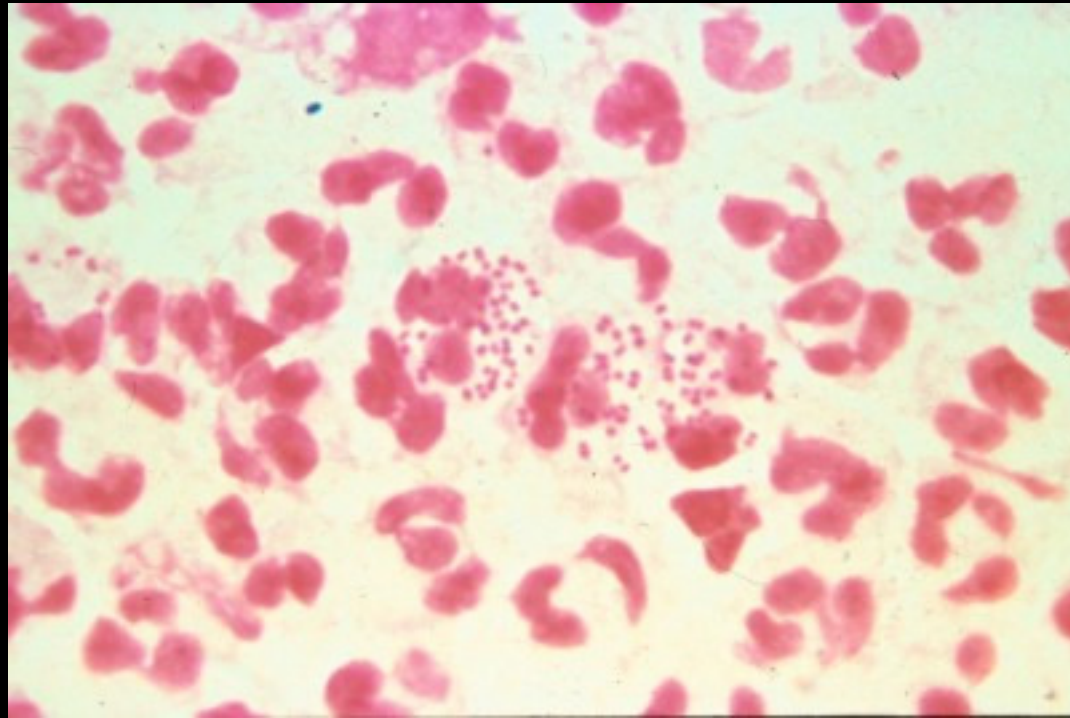

Neisseria gonorrhea - gram stain of urethral discharge



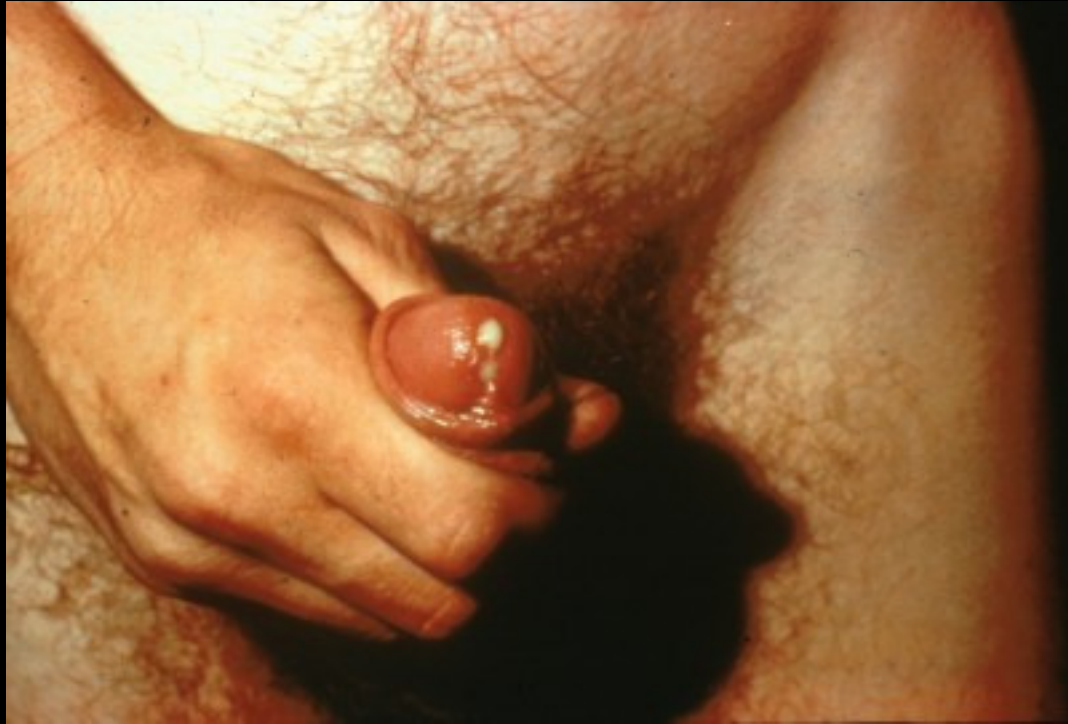

Gonococcal urethritis



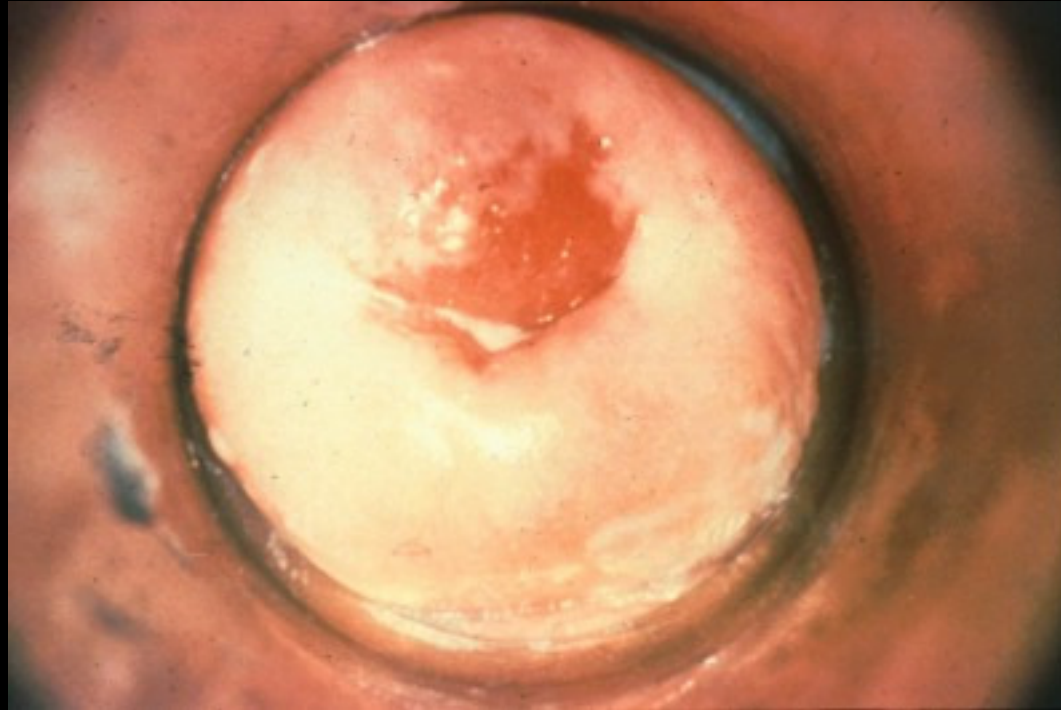

Gonococcal cervicitis

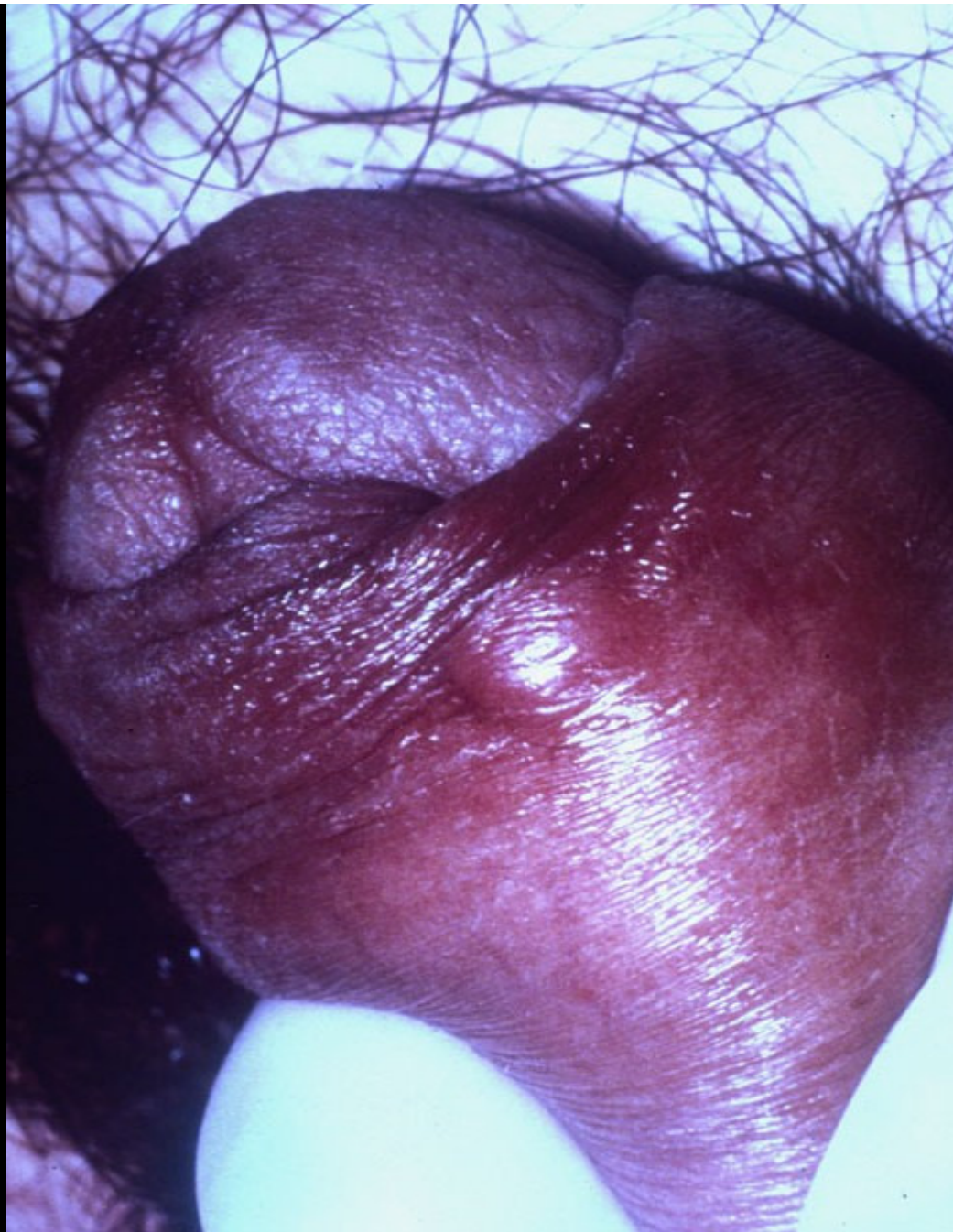

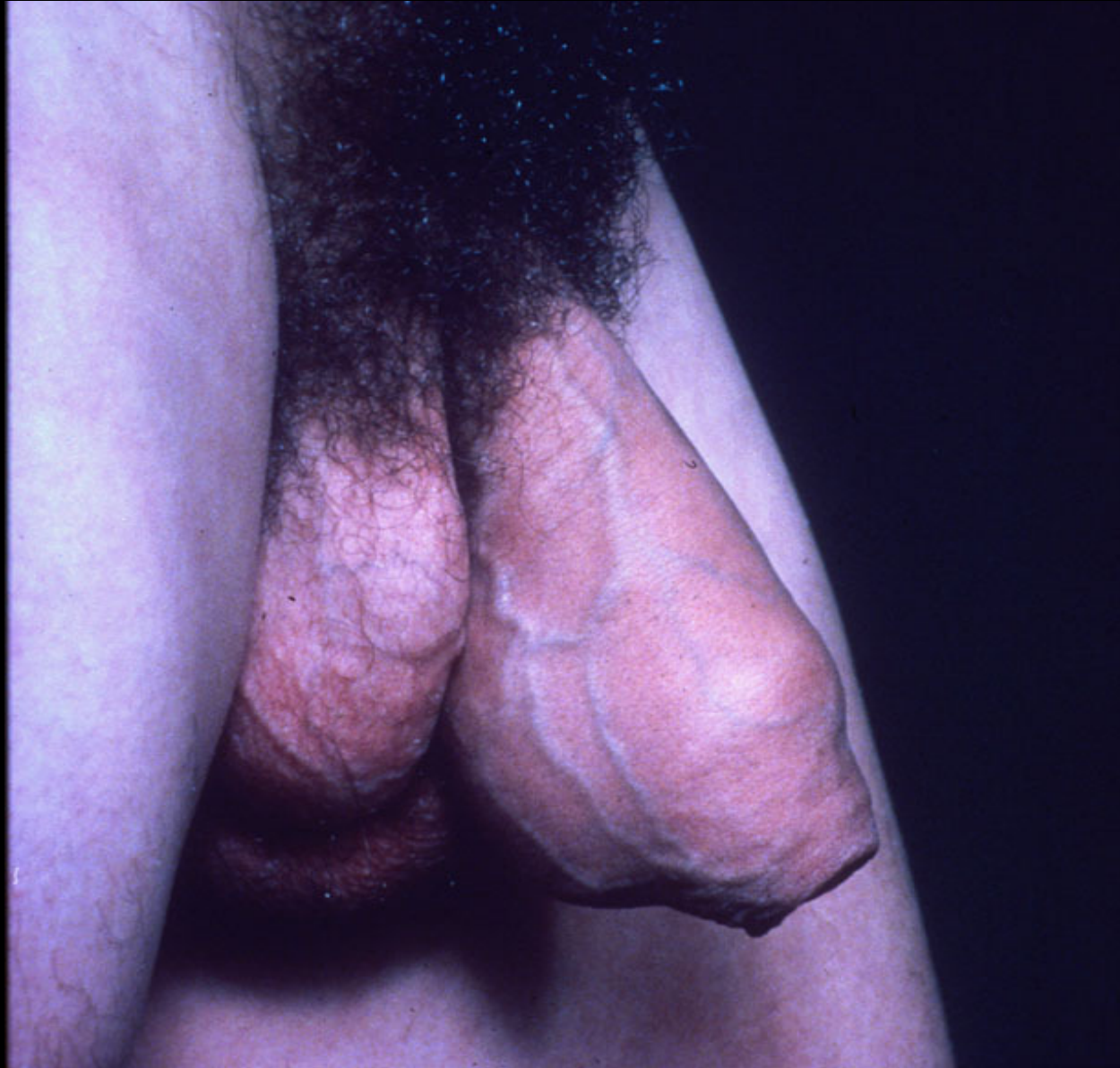

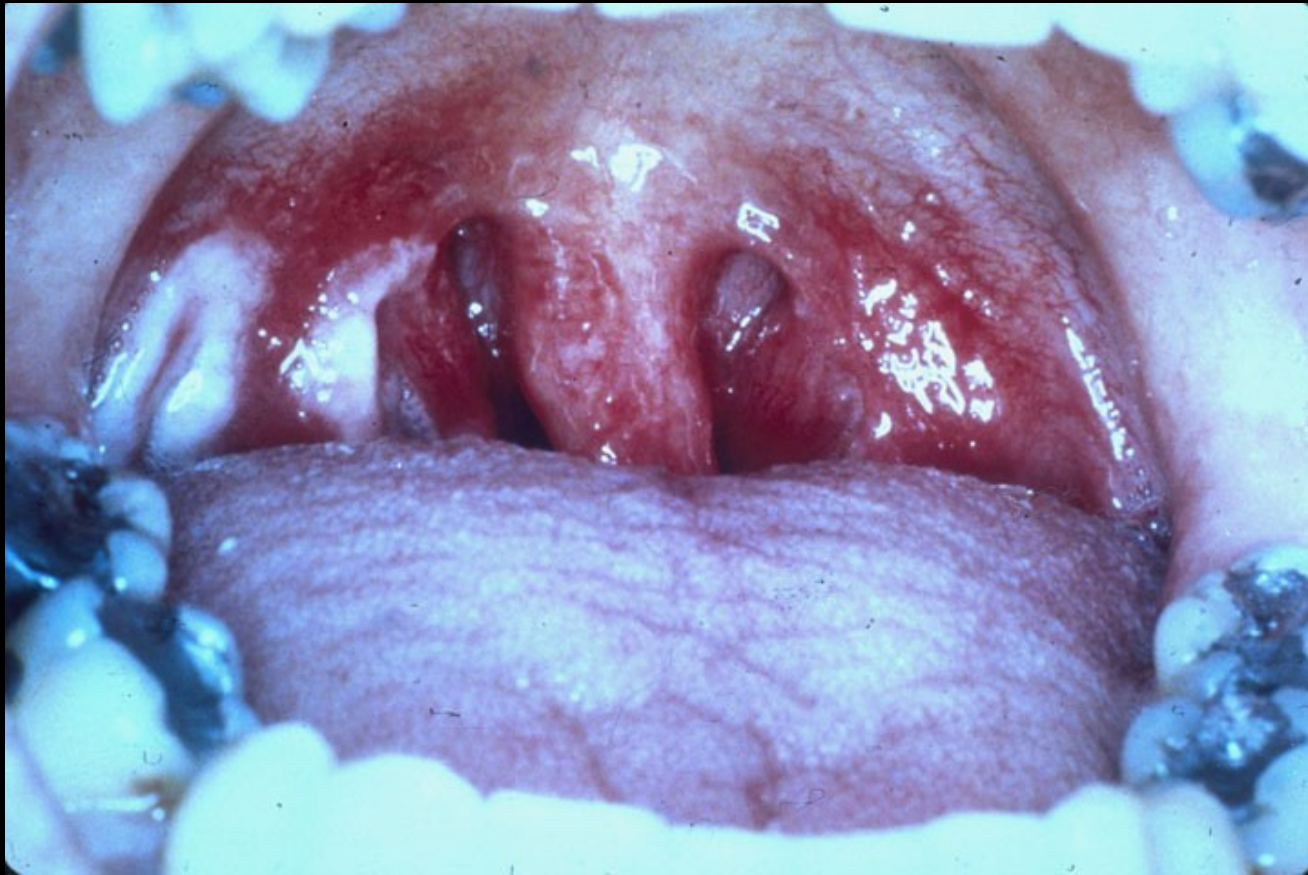

Pharyngeal Gonorrhea





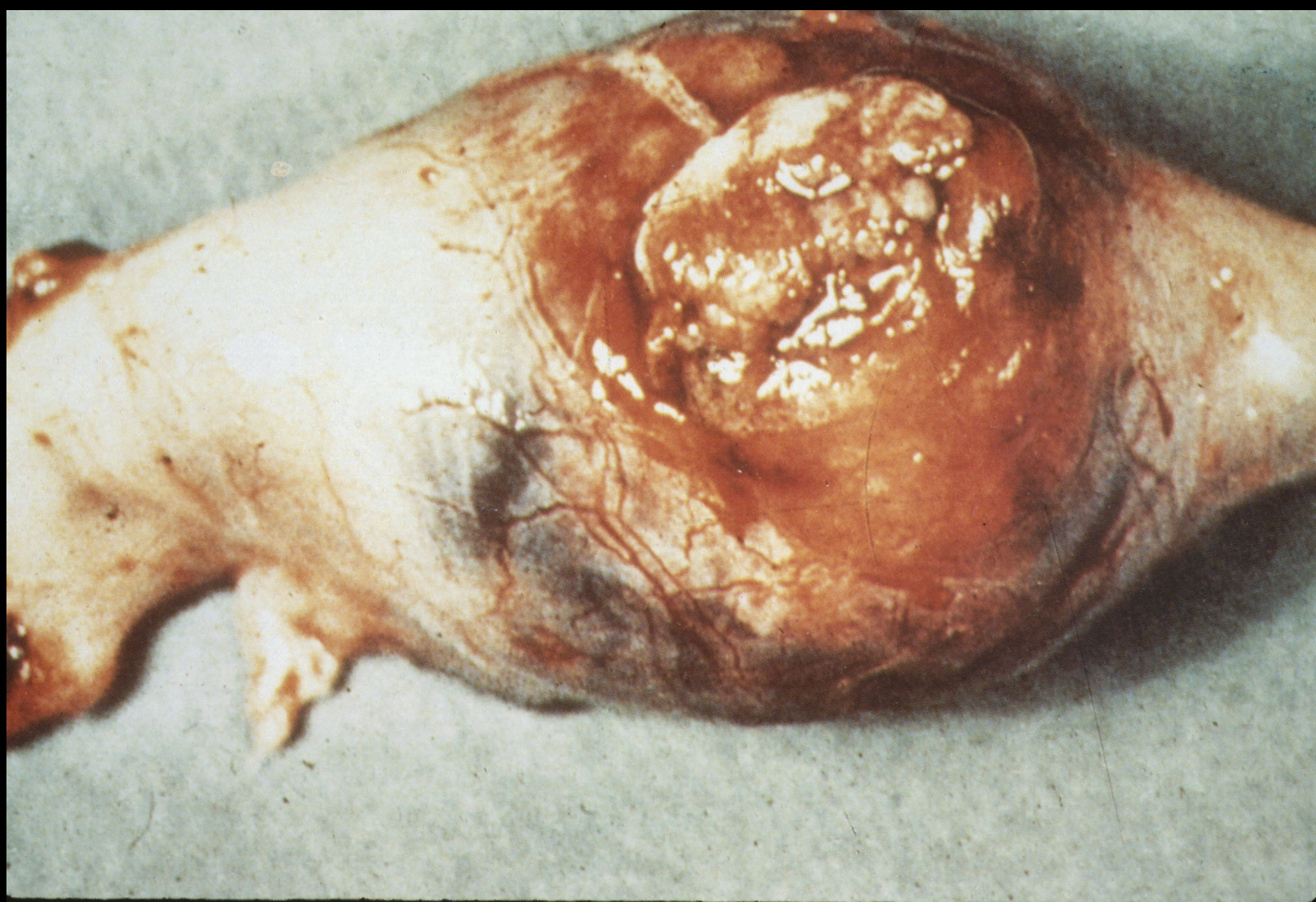

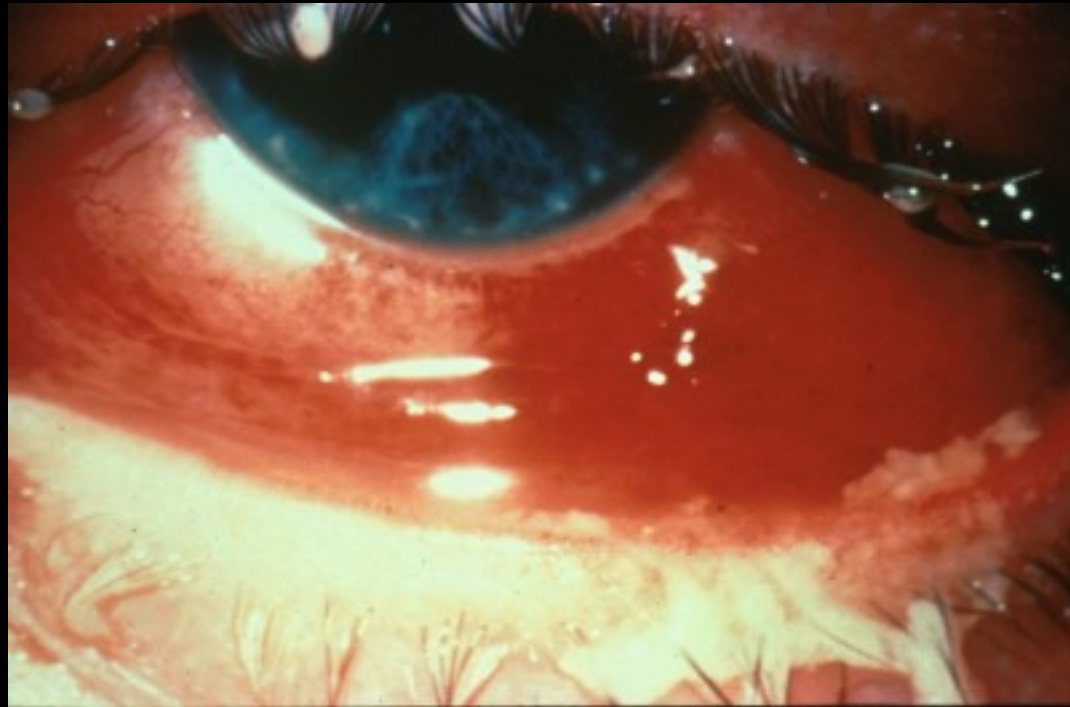

Gonococcal ophthalmia







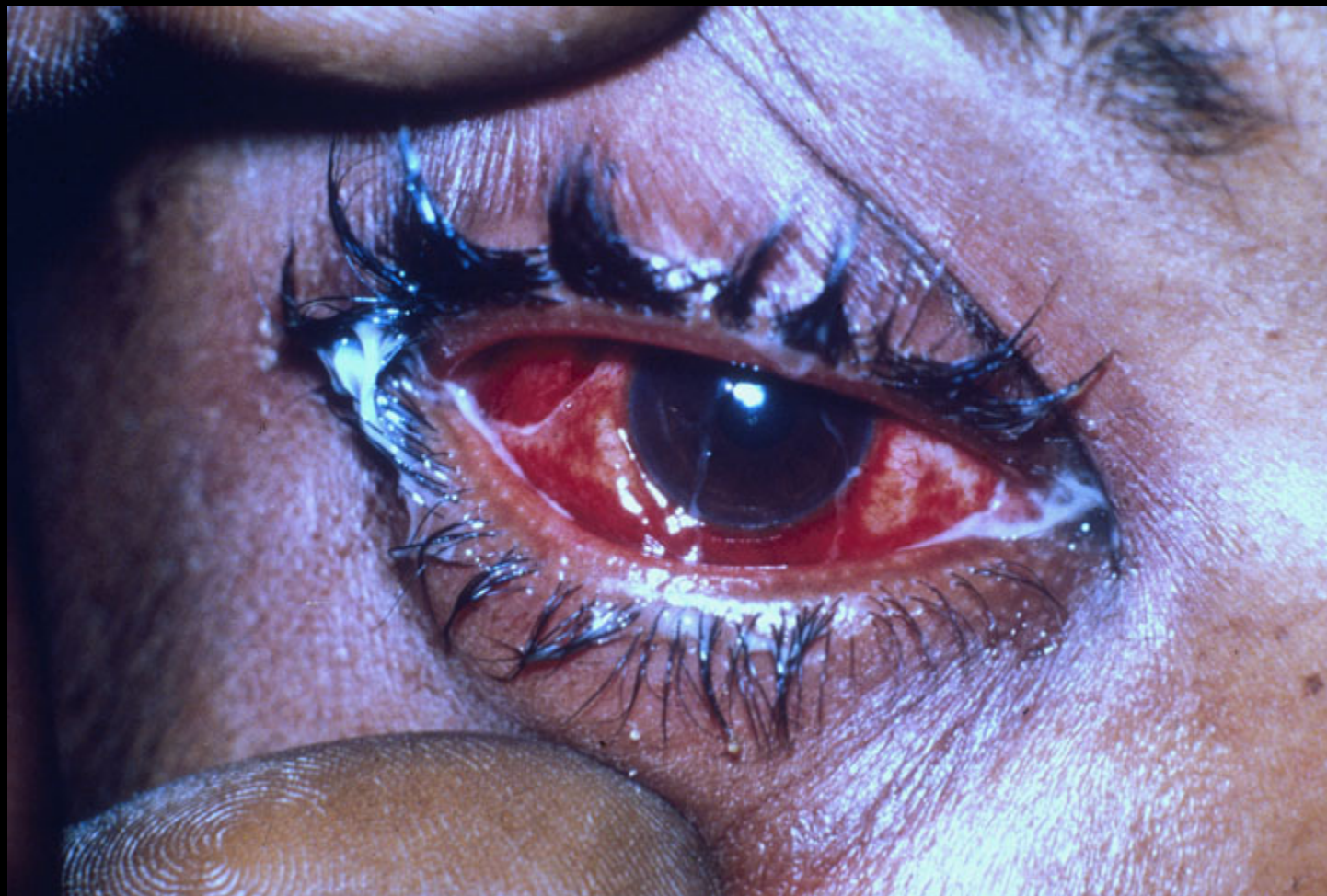

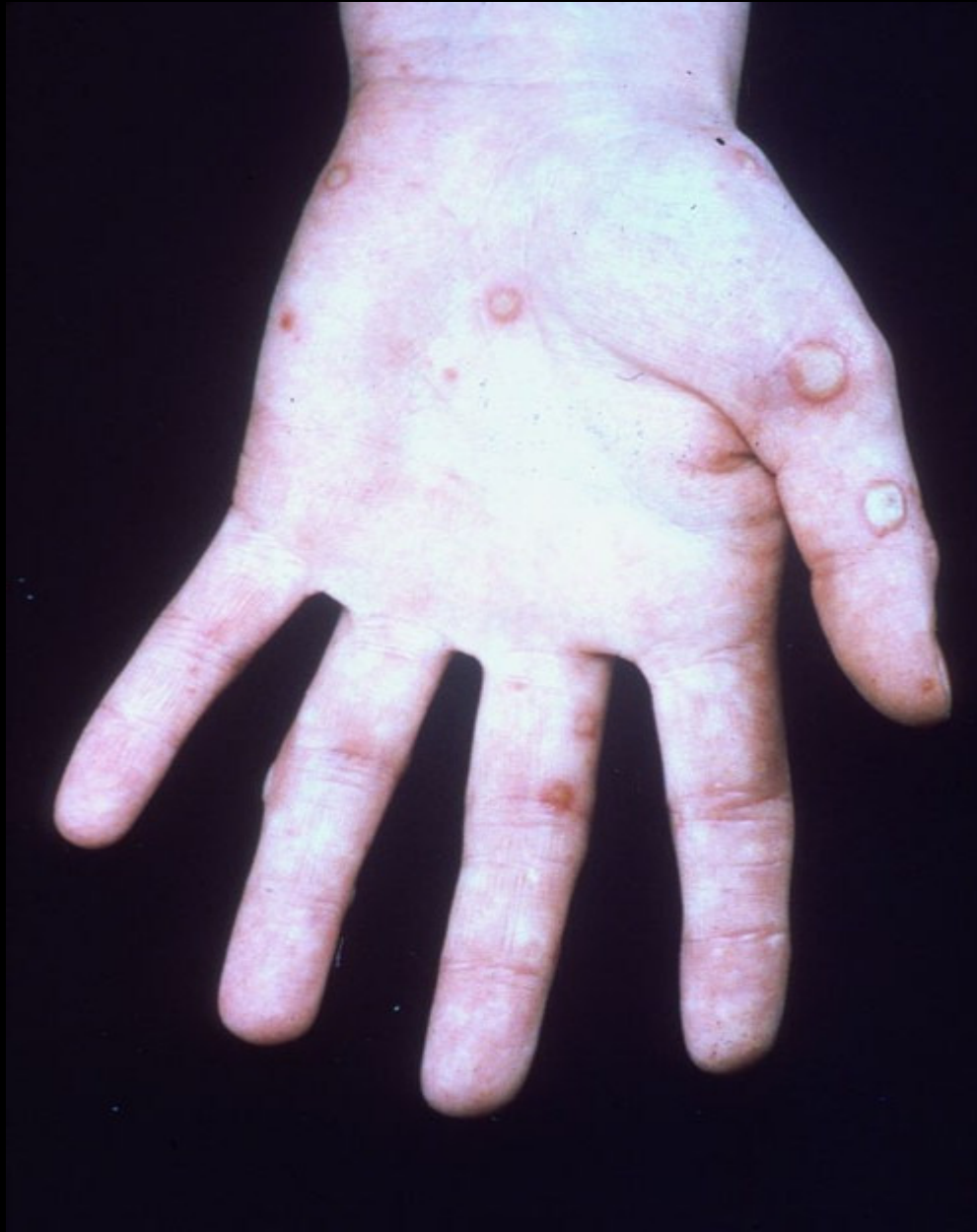

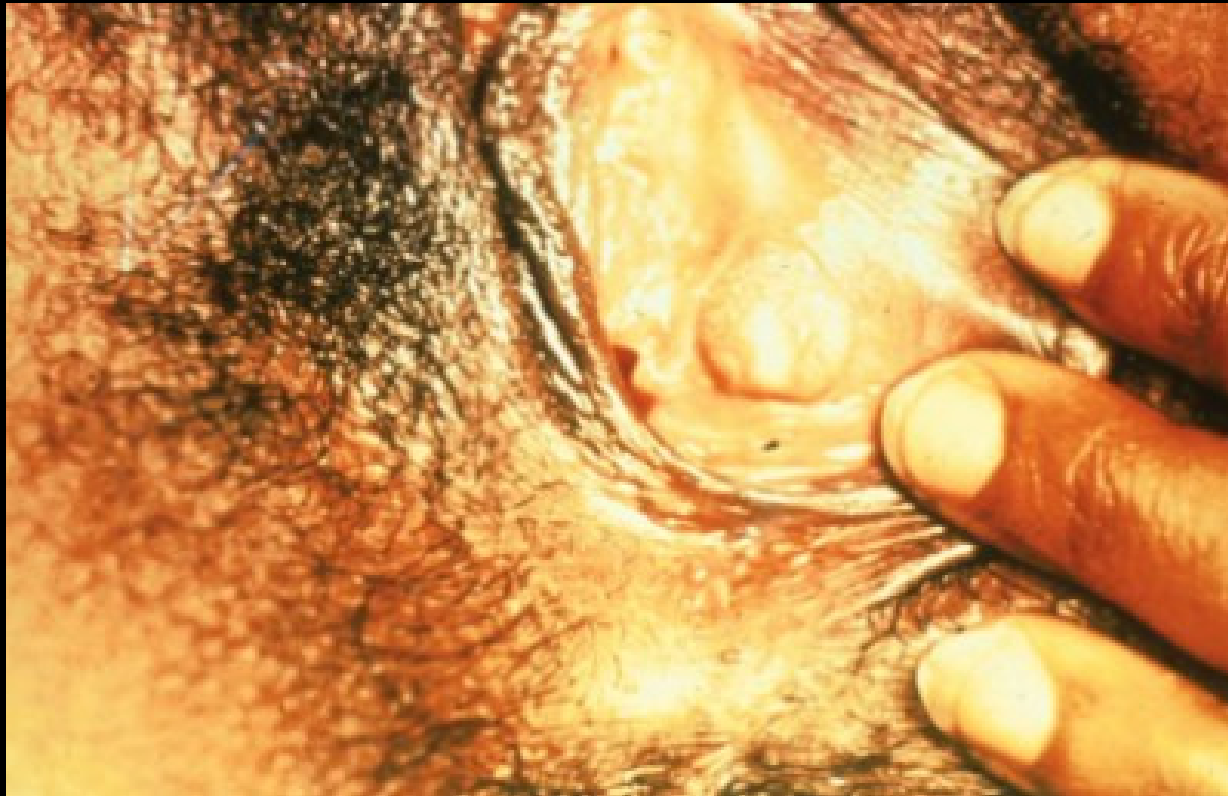

Bartholin's abscess



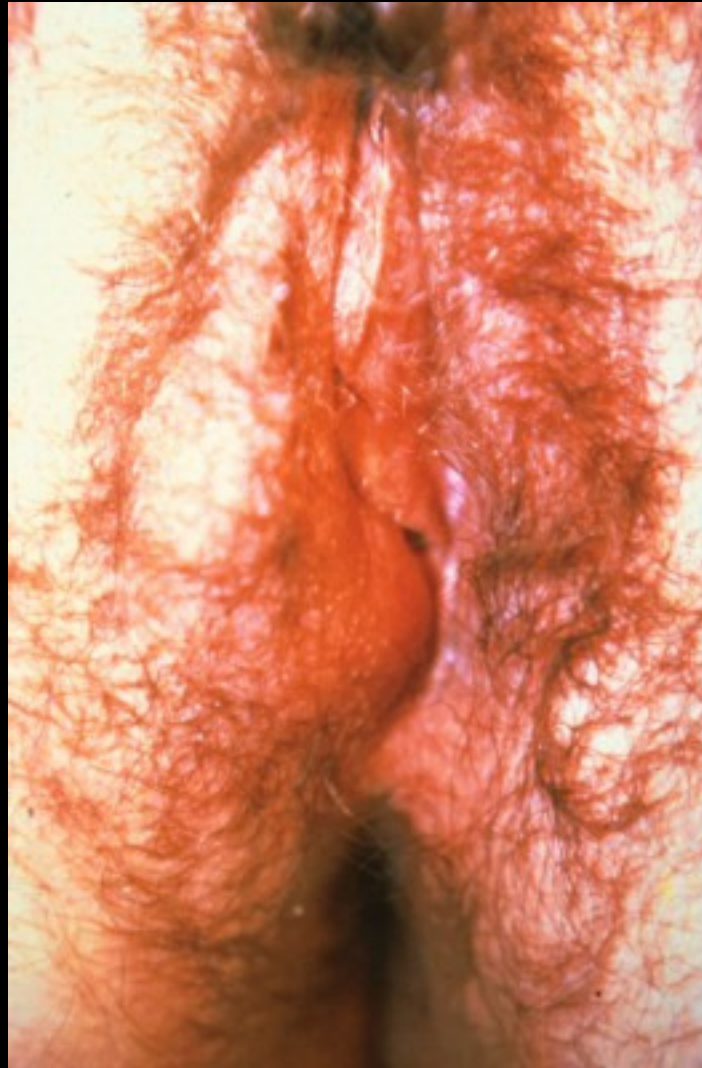

Bartholin's abscess



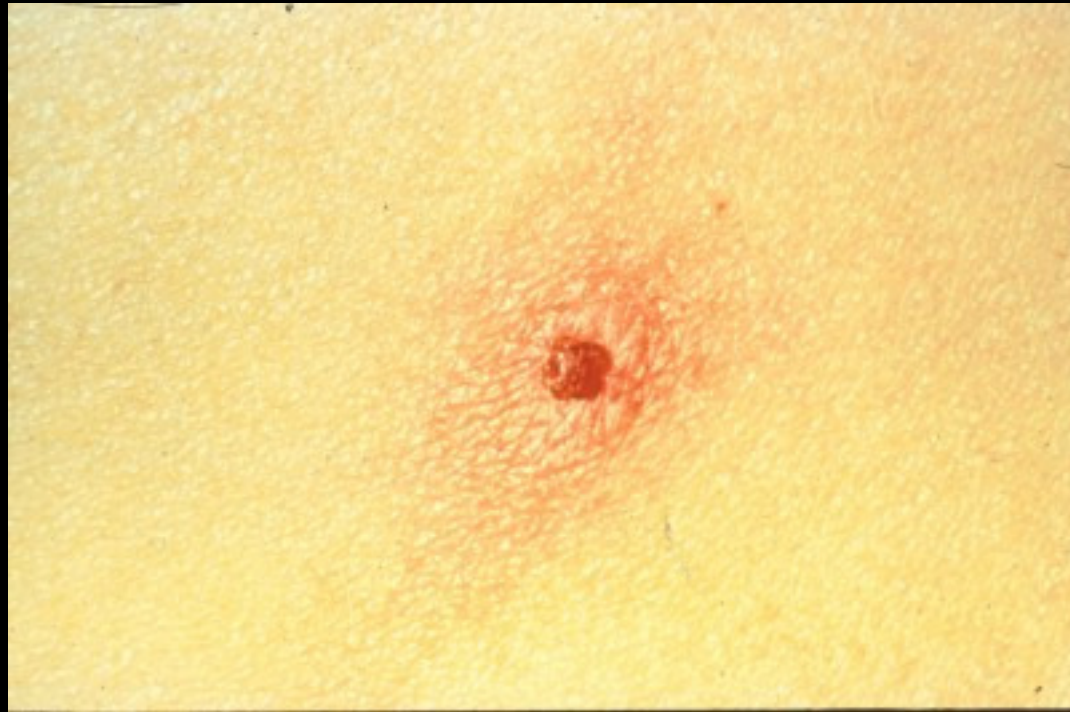

Disseminated gonorrhea - skin lesion



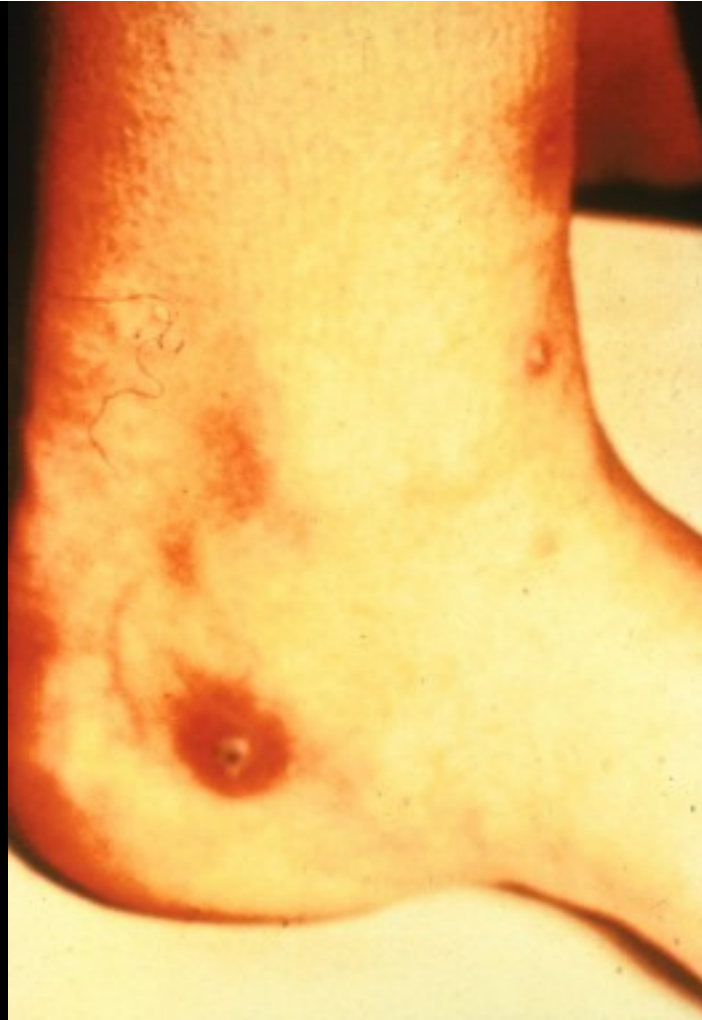

Disseminated gonorrhea - skin lesion

Chlamydia
Lymphogranuloma
venereum
LGV



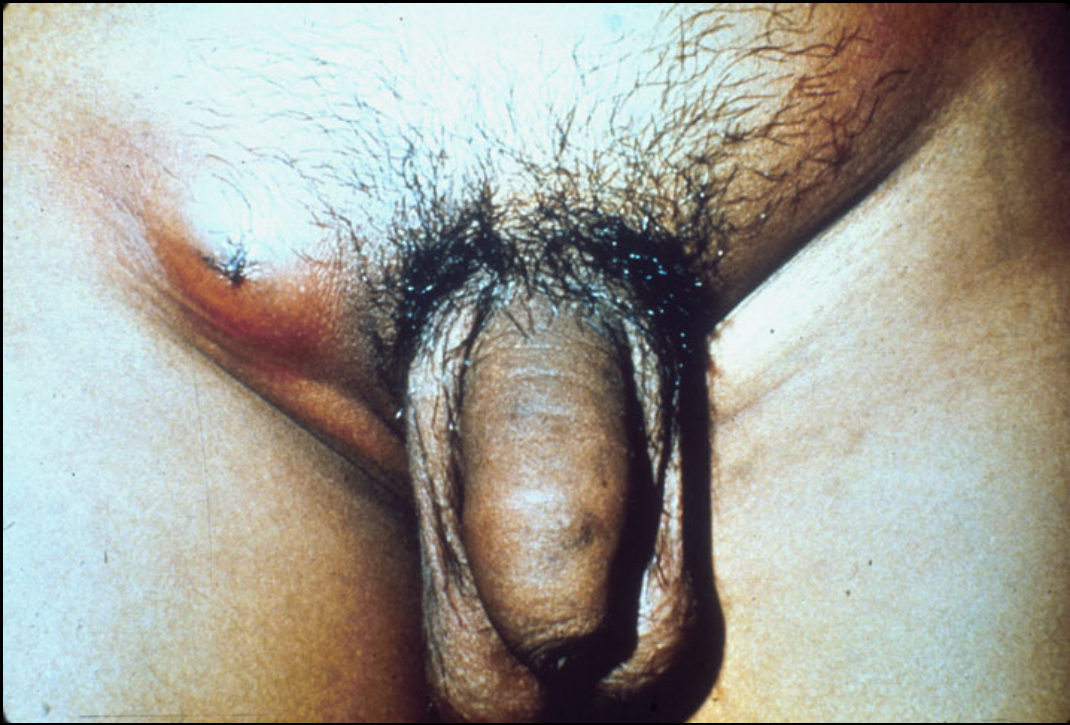

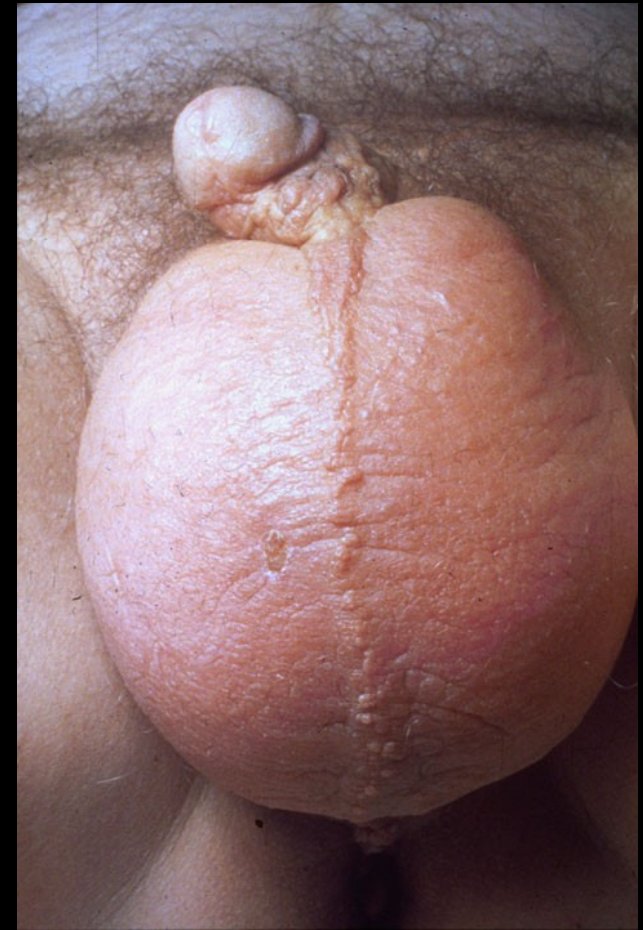

Chlamydia, Lymph nodes and
lymphatic vessels involvement



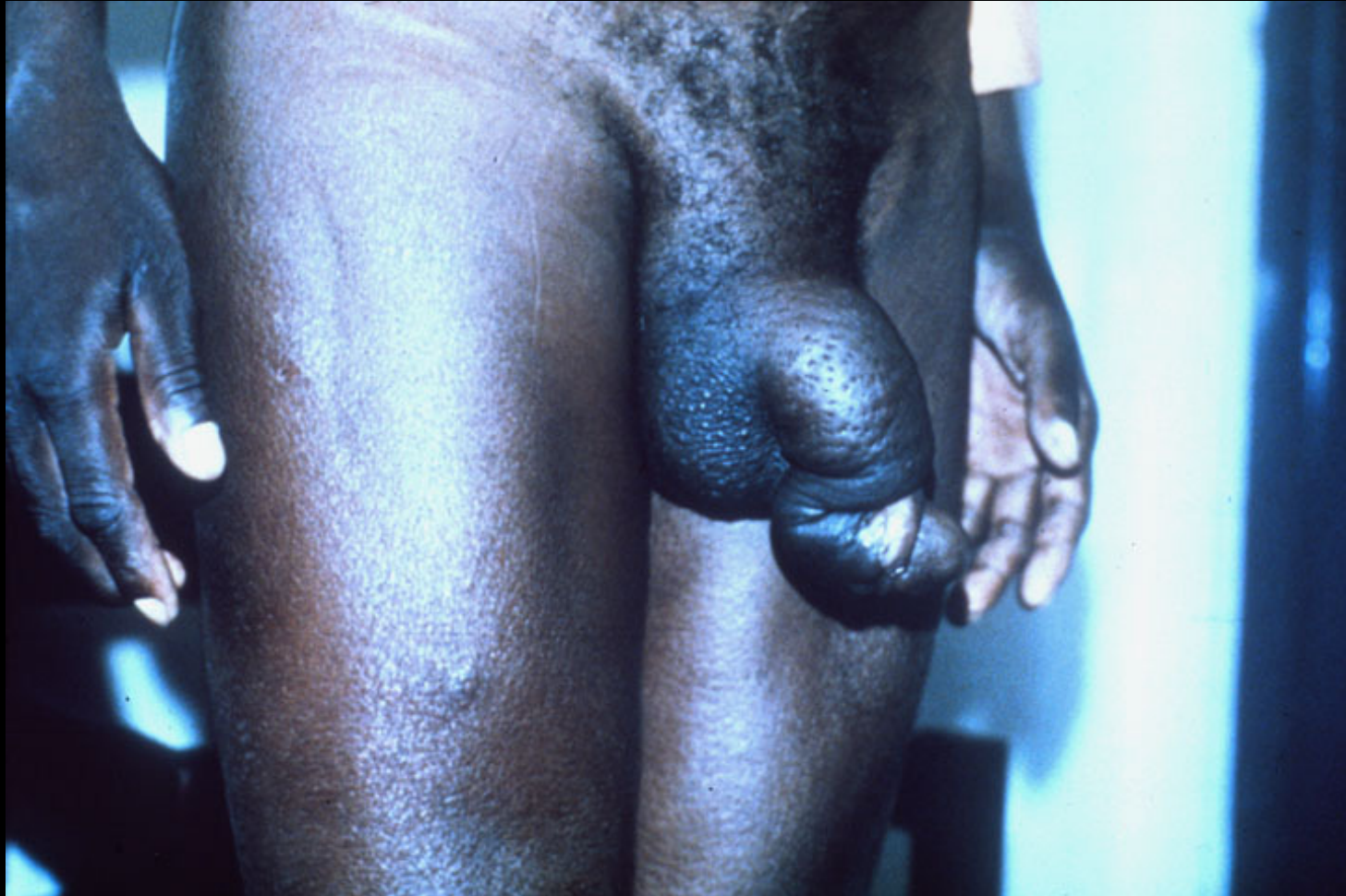

“Saxophone Penis”



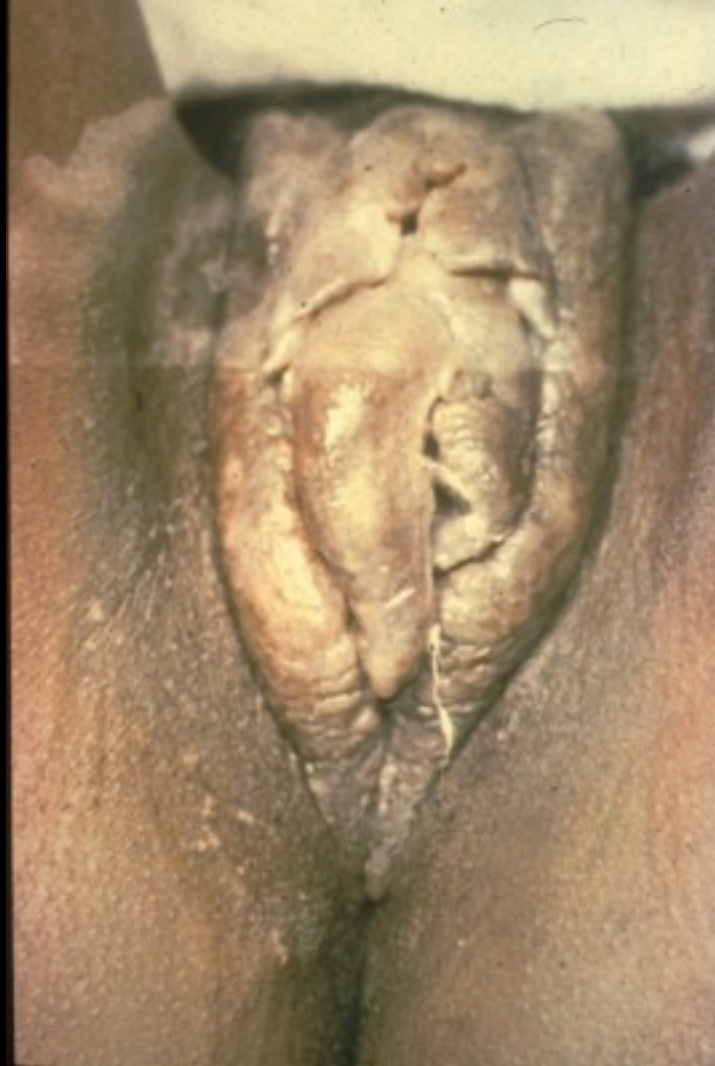

**Chronic lymphogranuloma venereum in female.
Genital elephantiasis**



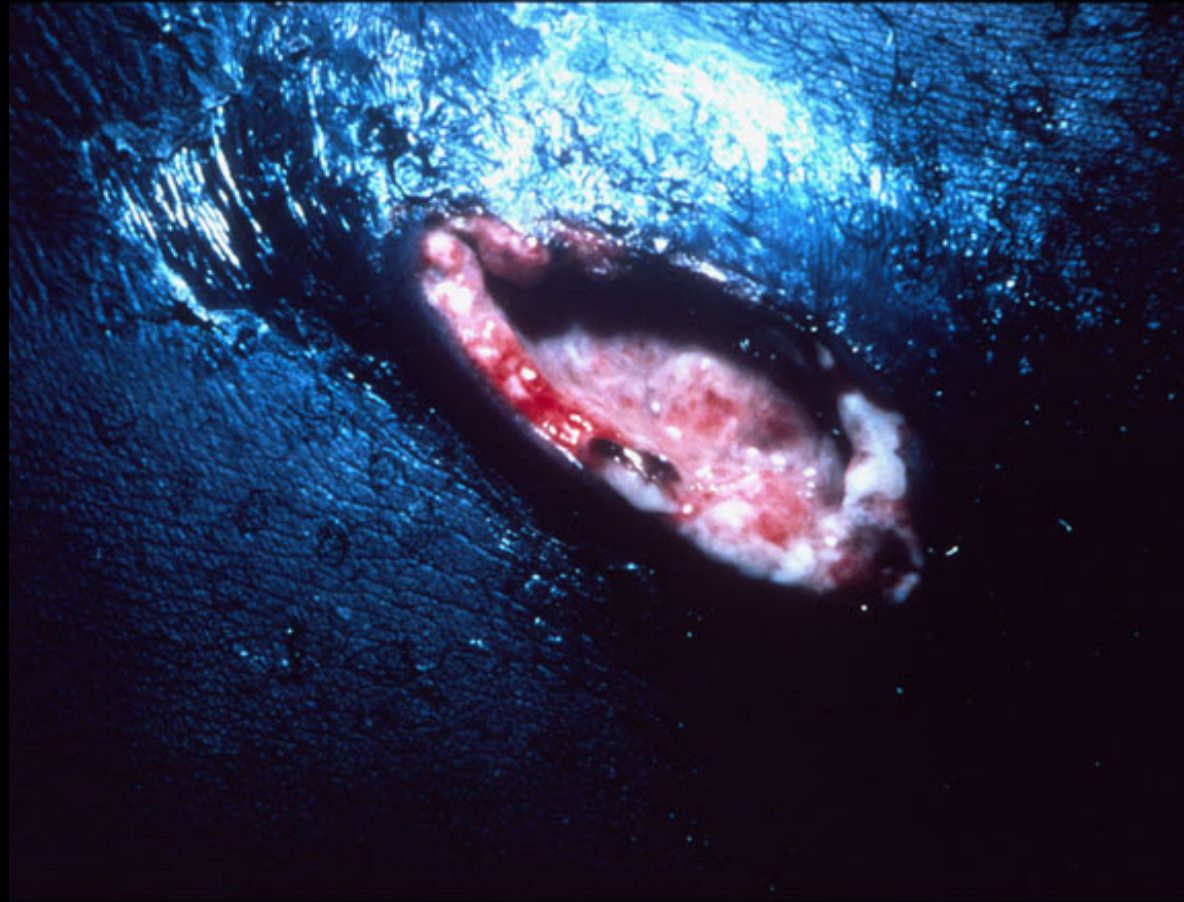

Ruptured lymph node



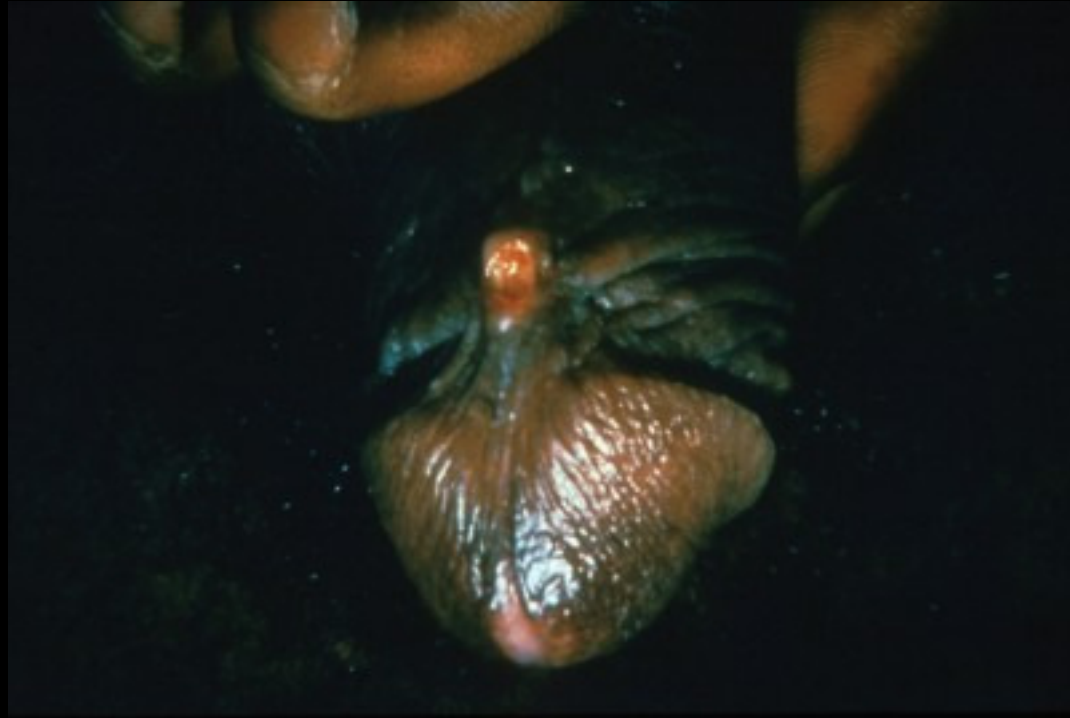

LGV primary lesion

Syphilis

**One Night with Venus and a
lifetime with Mercury**



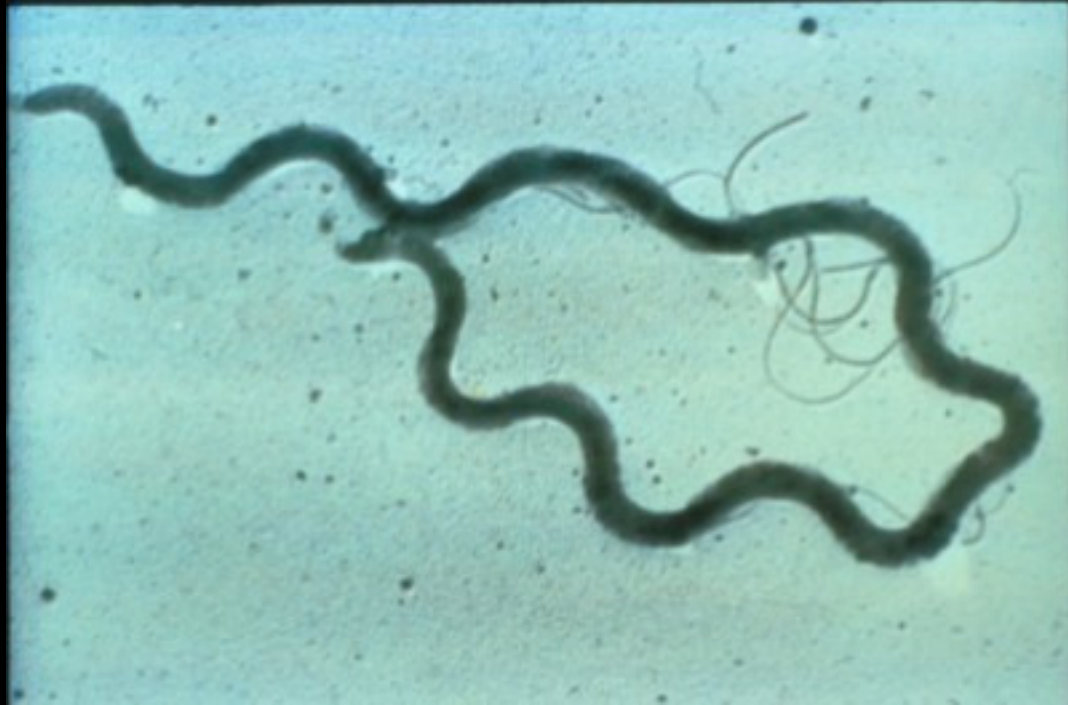

Syphilis - *Treponema pallidum*



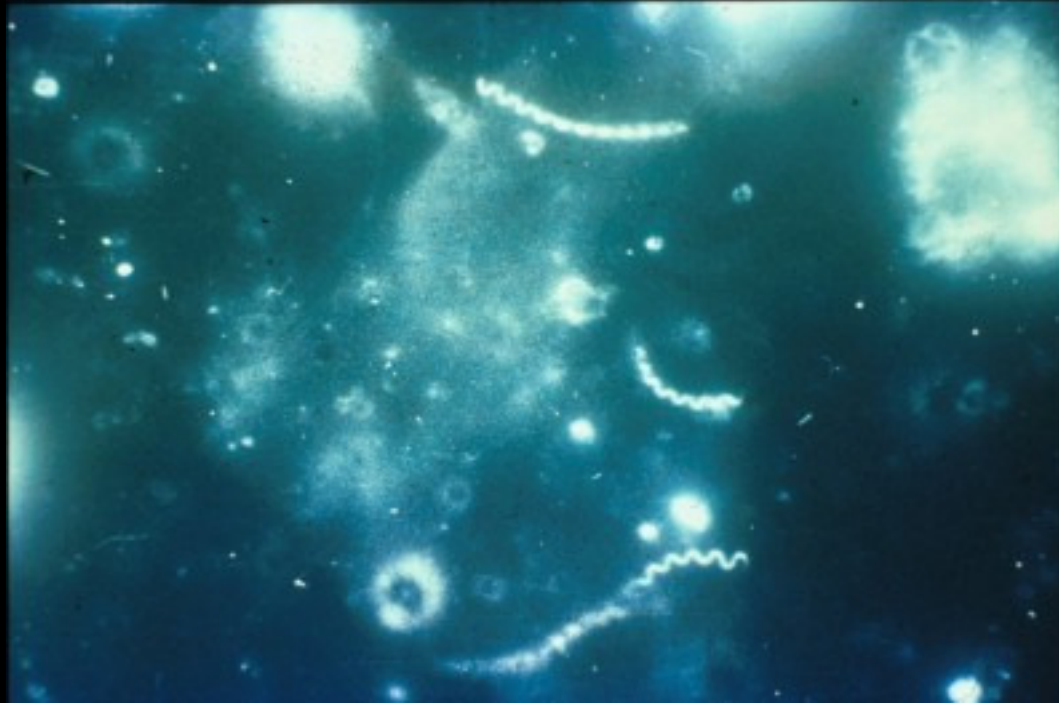

Syphilis - *Treponema pallidum* on darkfield



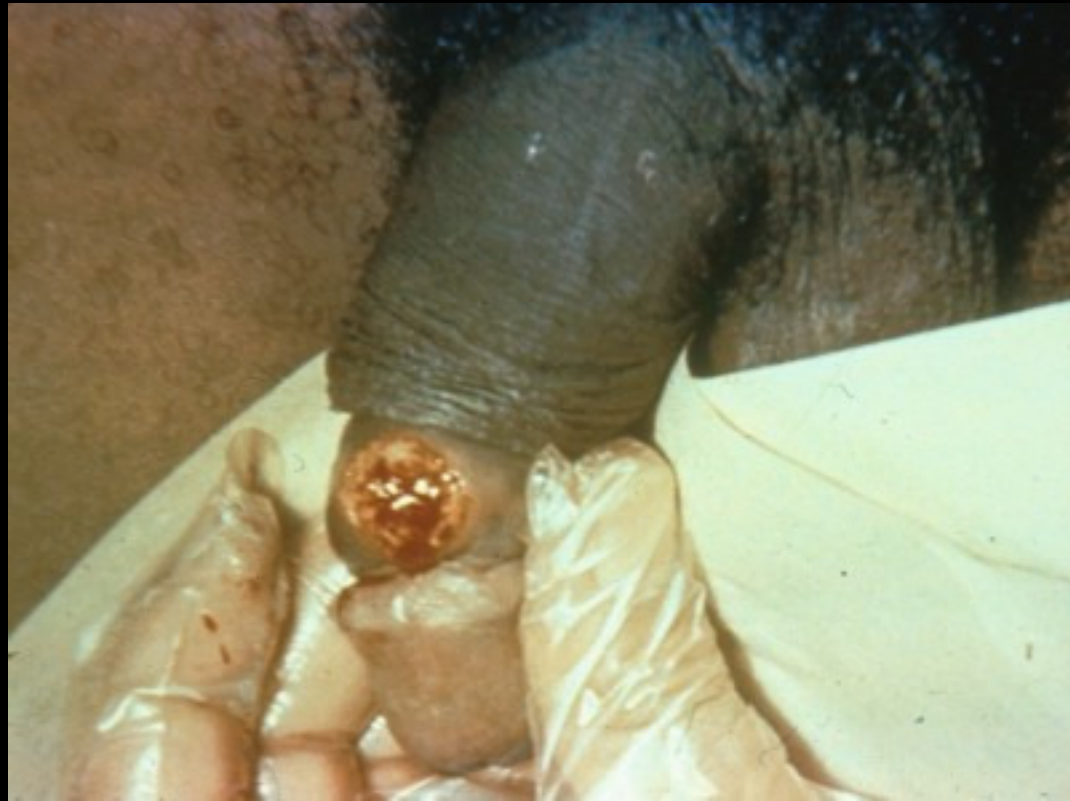

Primary syphilis-chancere



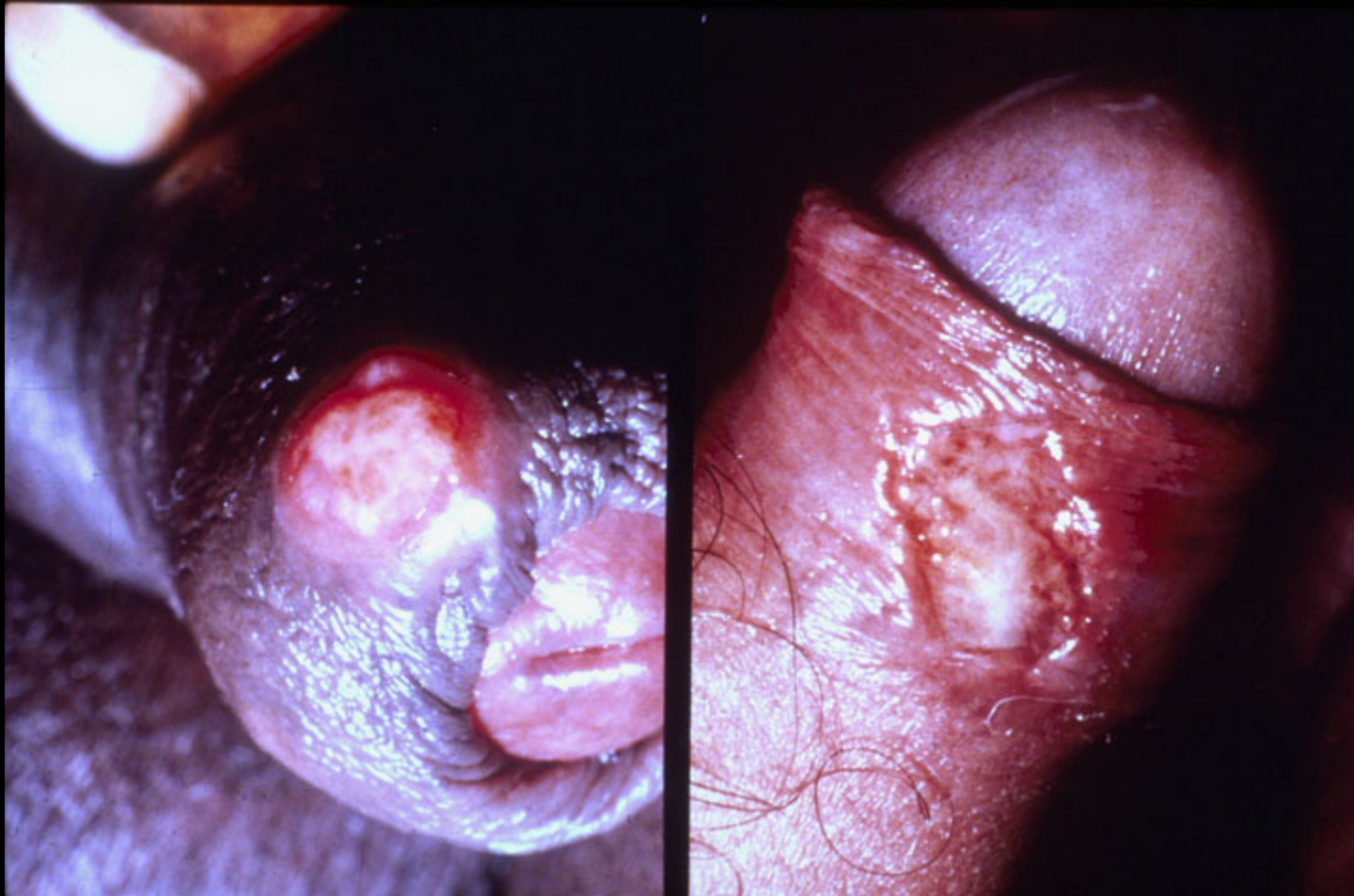

Primary syphilis-chancere



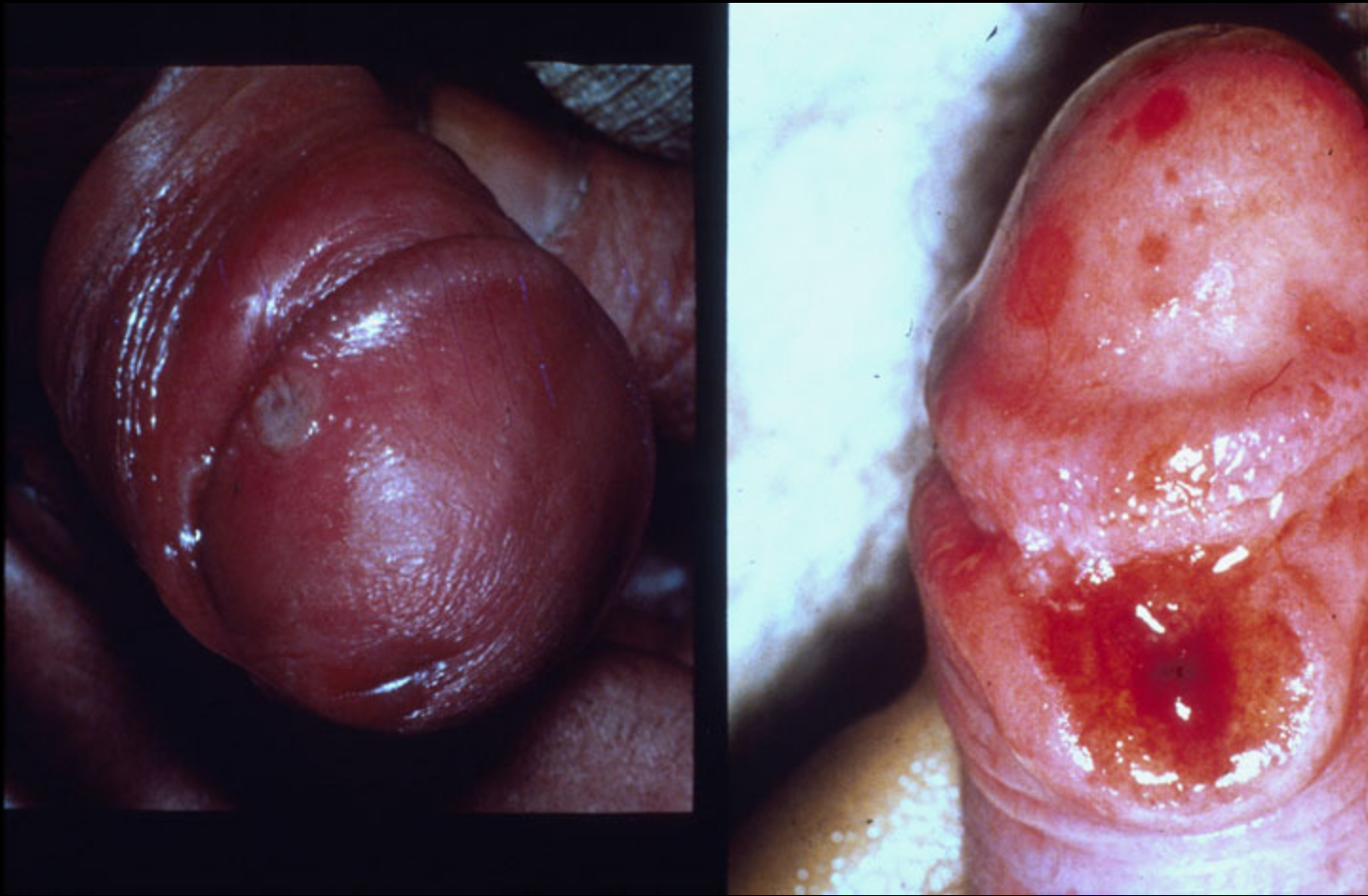

Primary syphilis-chancere



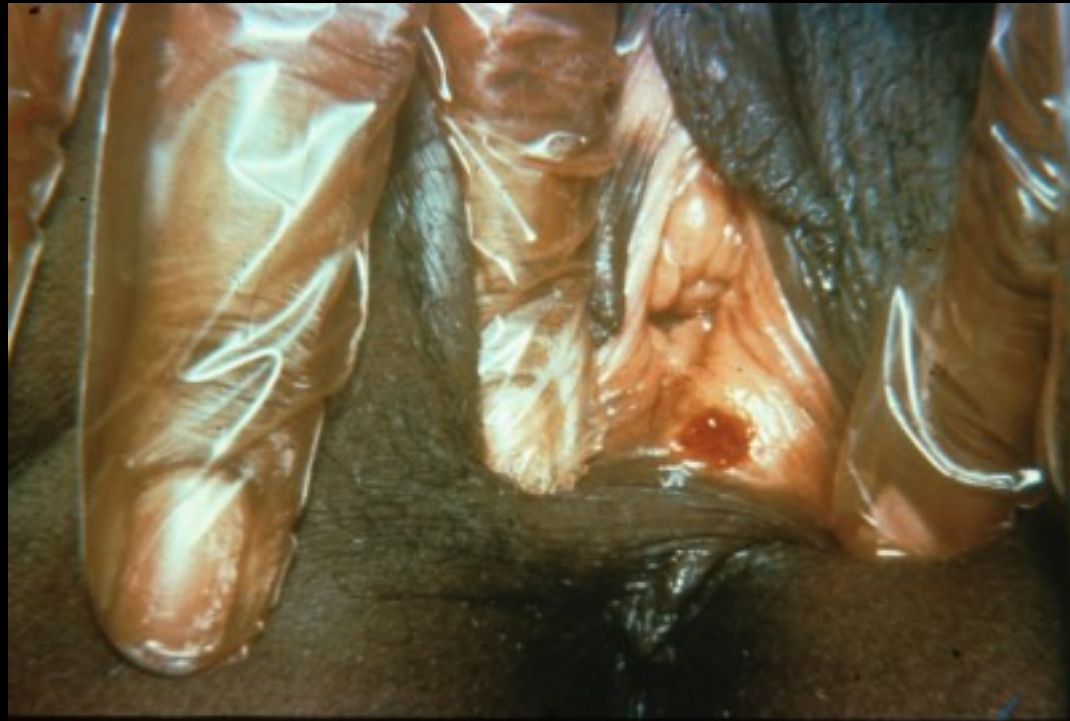

Primary syphilis-chancere



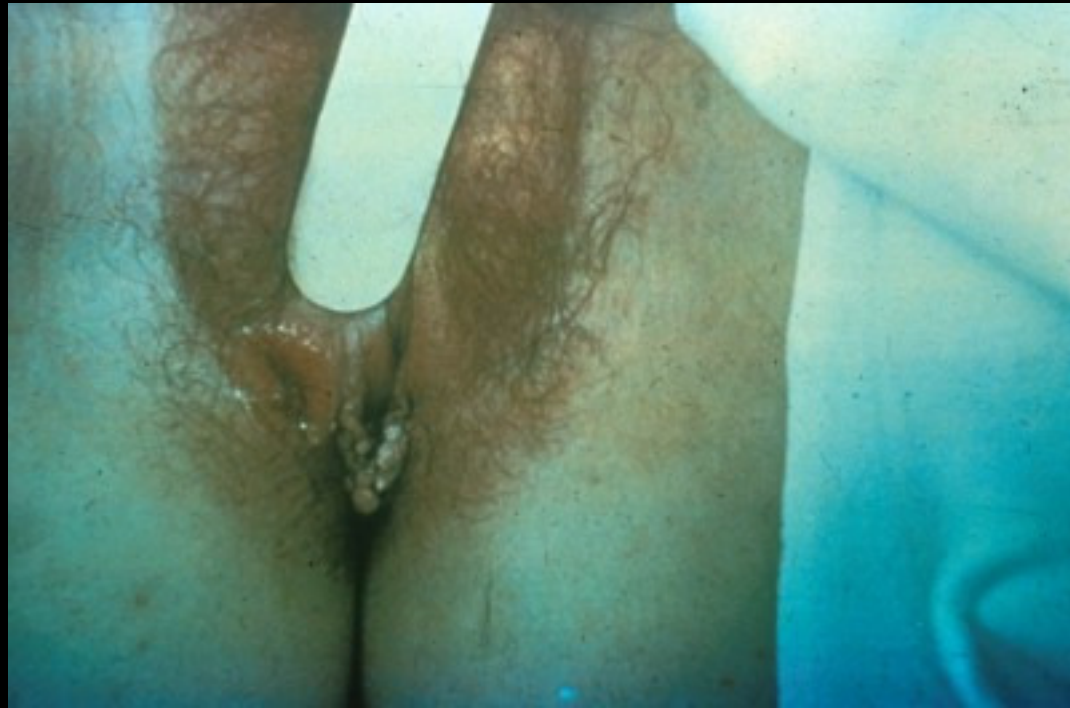

Primary syphilis-chancere



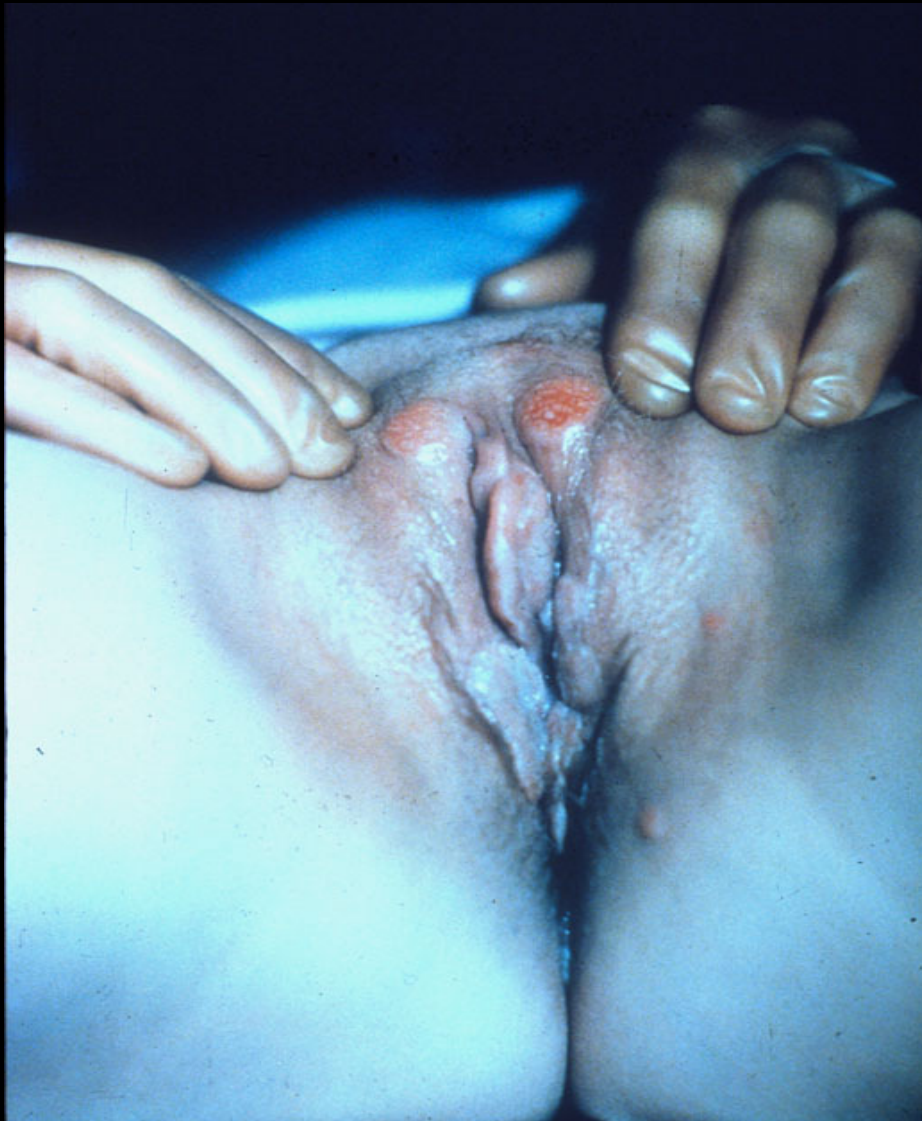

“Kissing chancres”



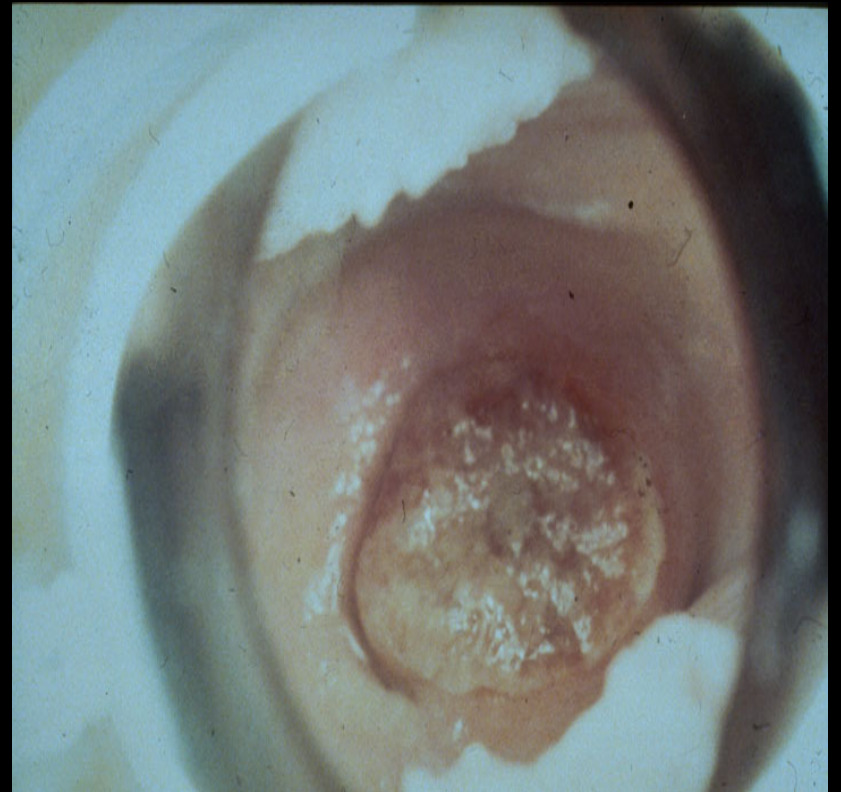

**Primary chancre of
the cervix**



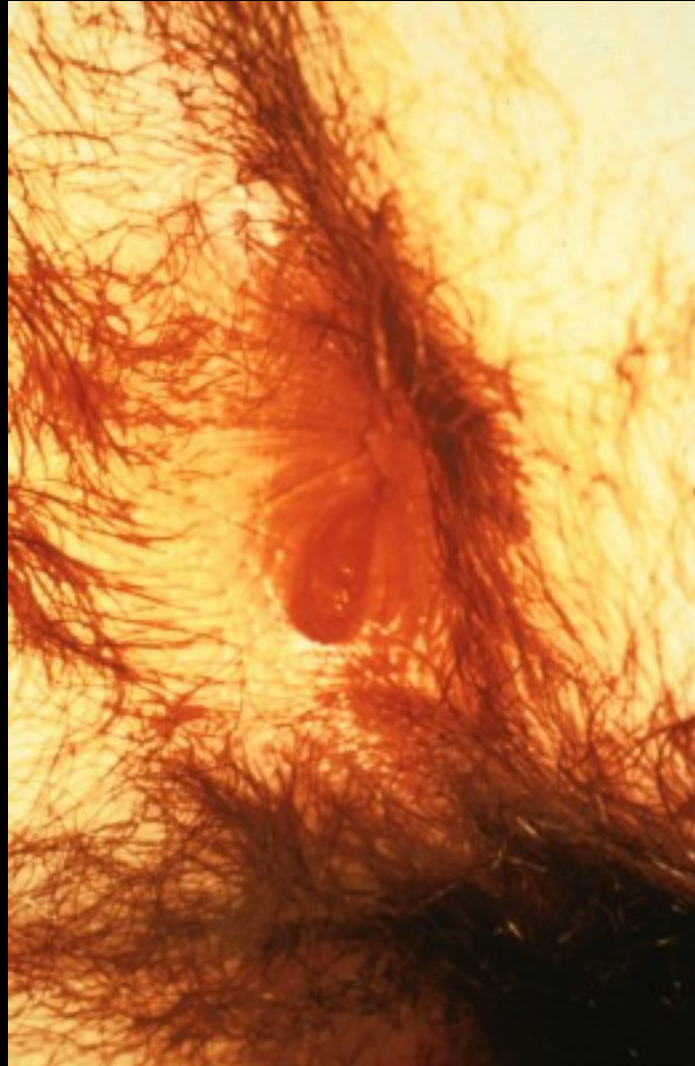

Primary syphilis - chancre of anus



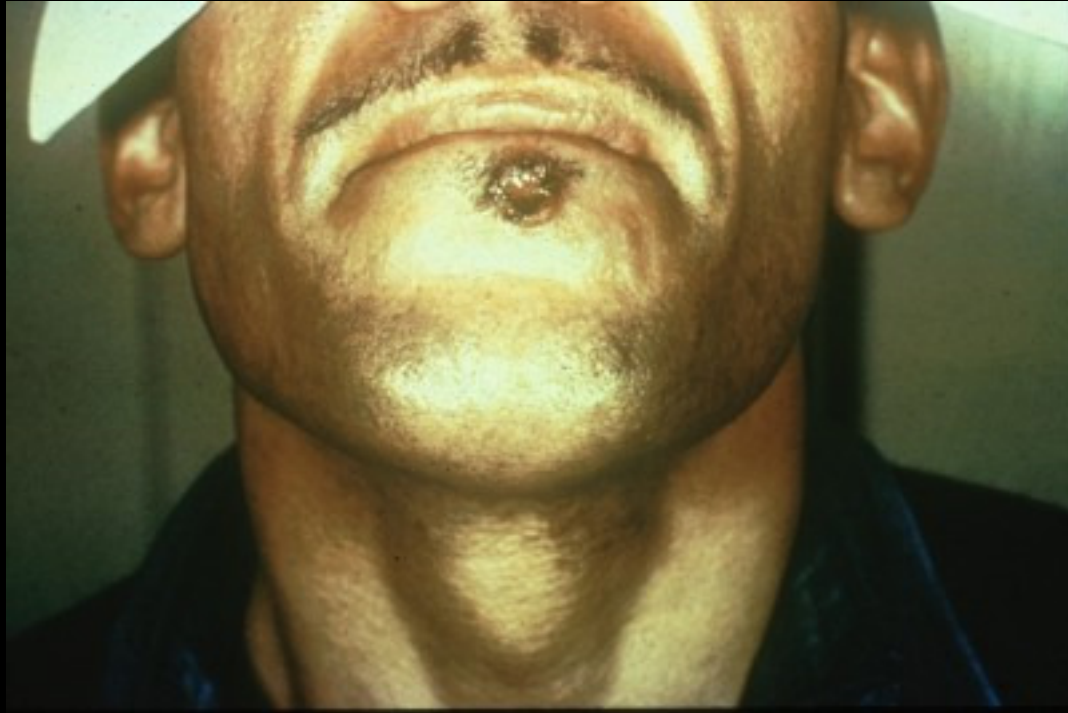

Primary syphilis-chancere





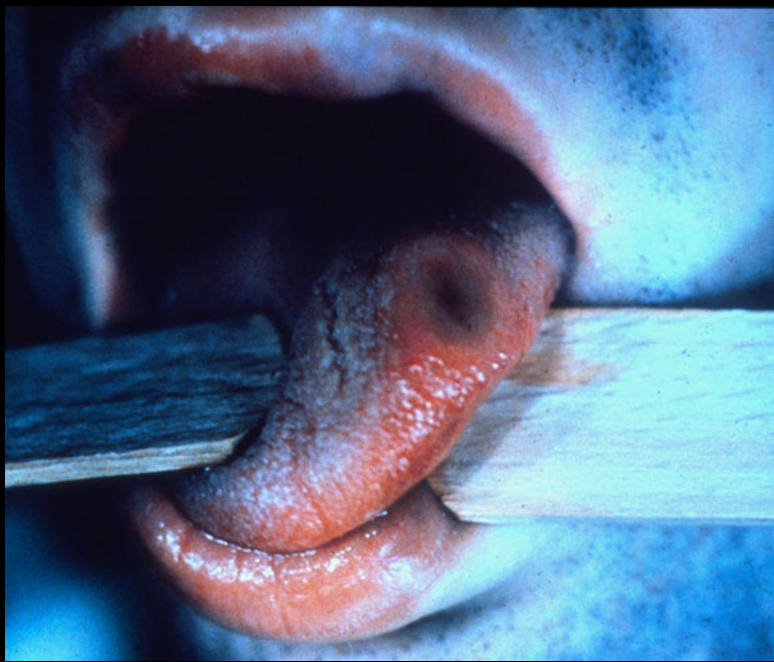

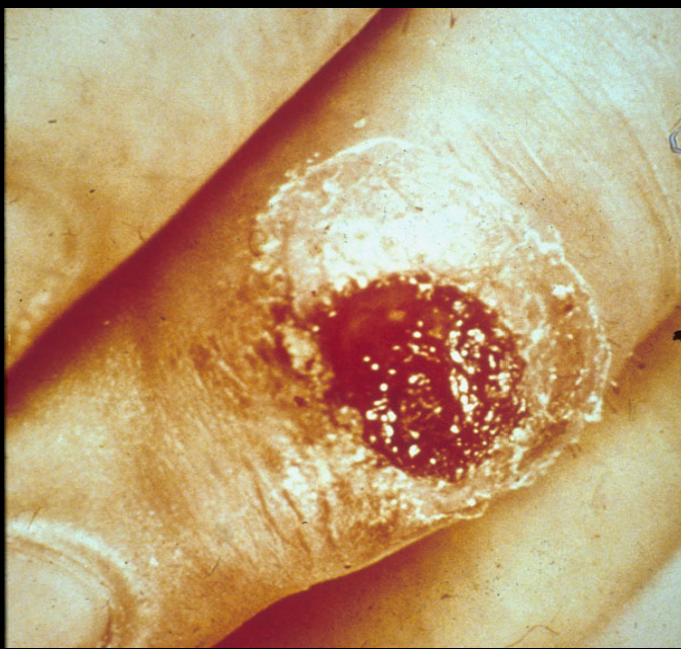

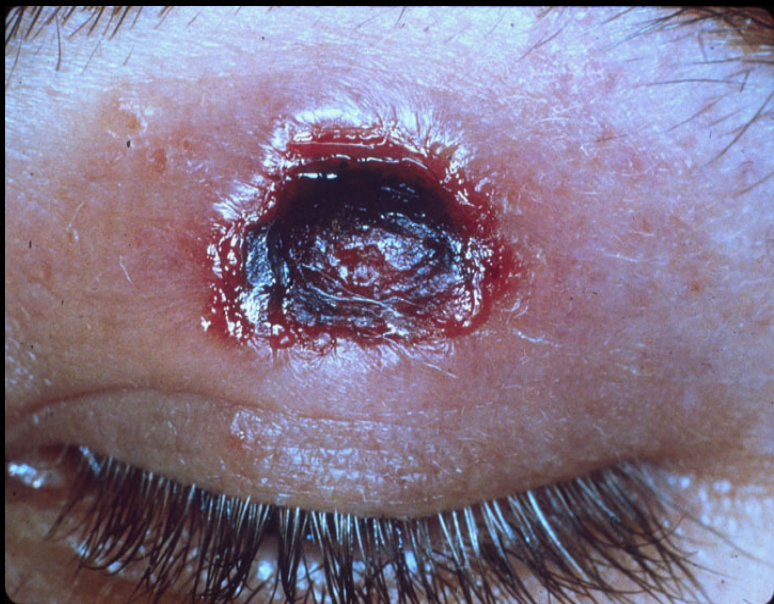

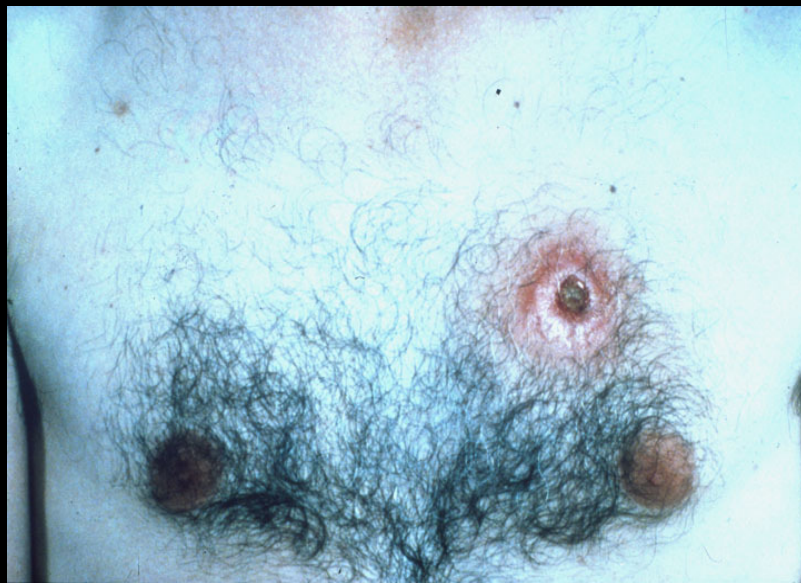

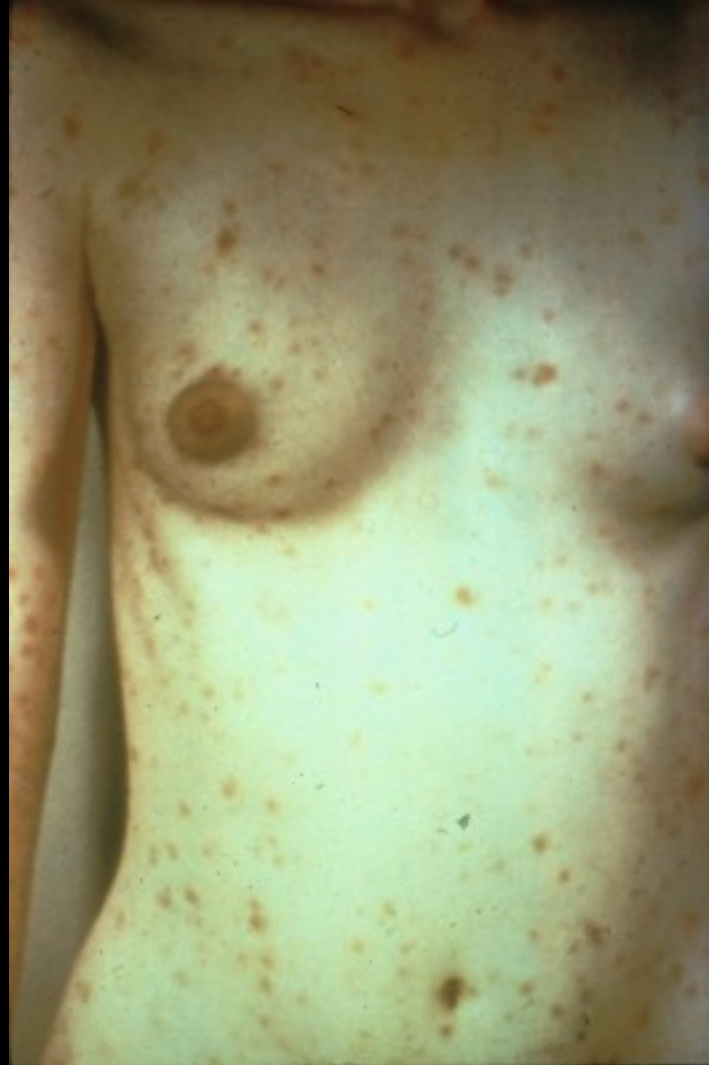

Secondary syphilis - papulosquamous rash



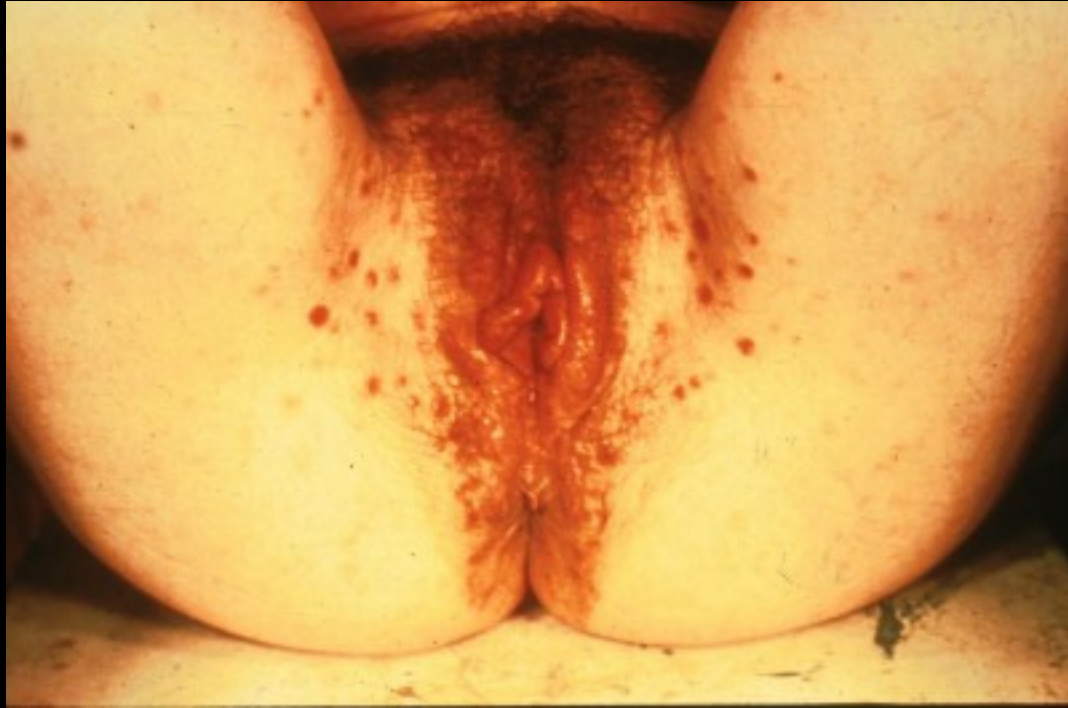

Secondary syphilis - papulo-pustular rash



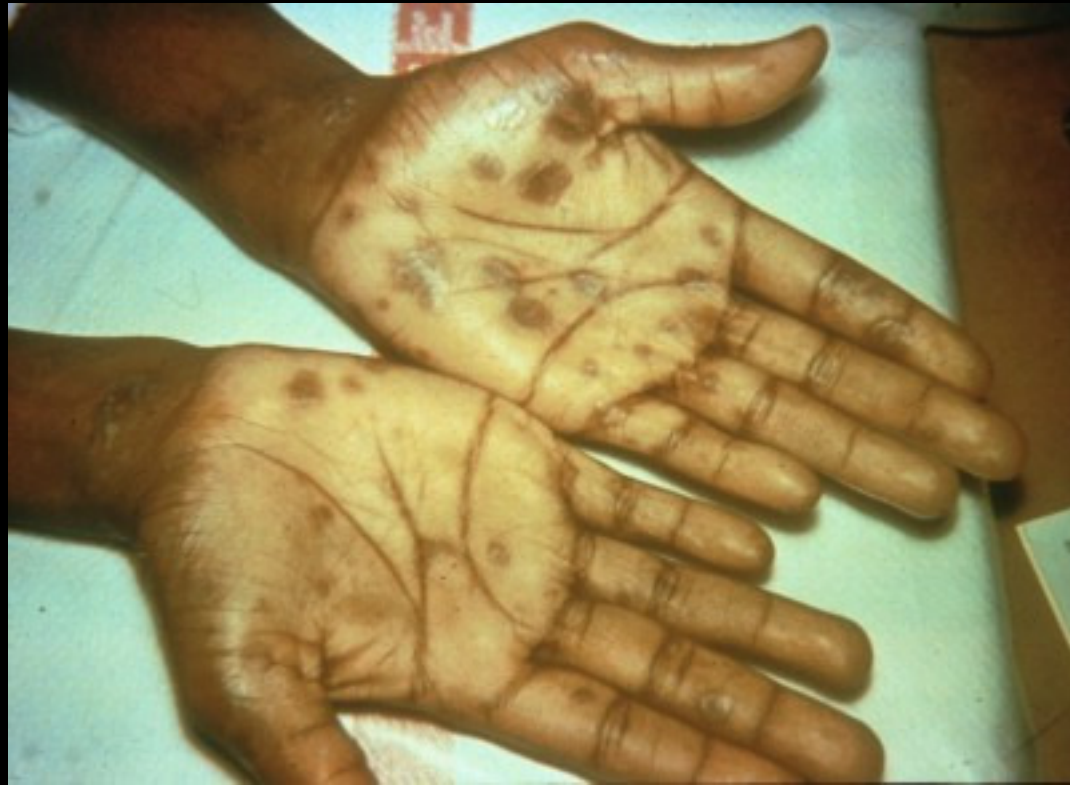

Secondary syphilis



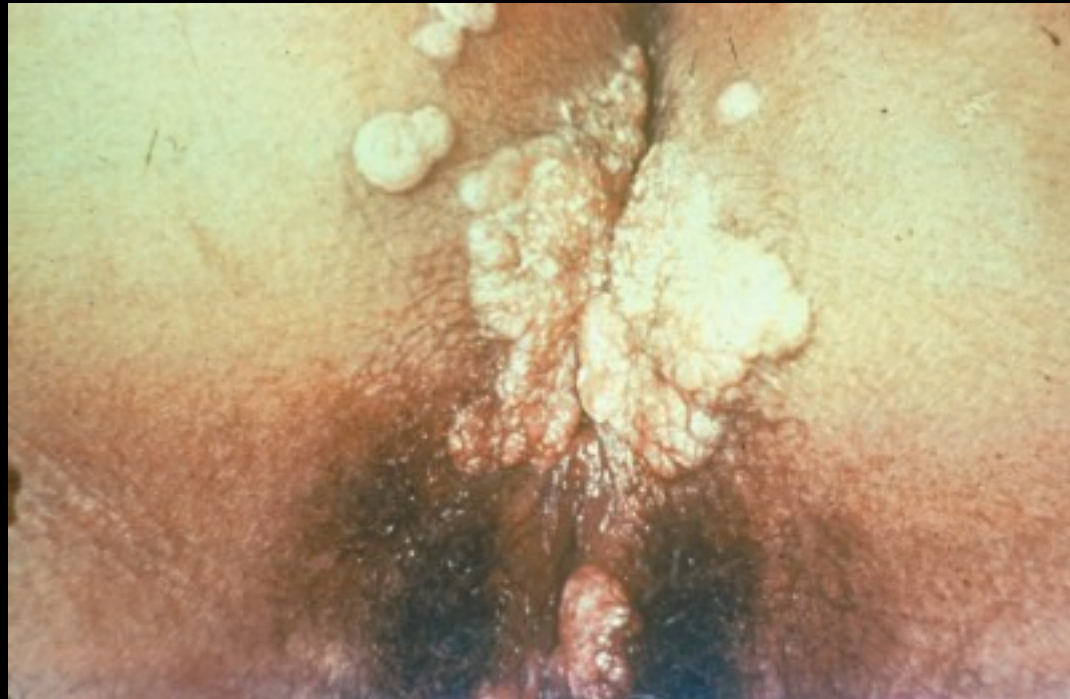

Secondary syphilis - condyloma lata



Secondary syphilis



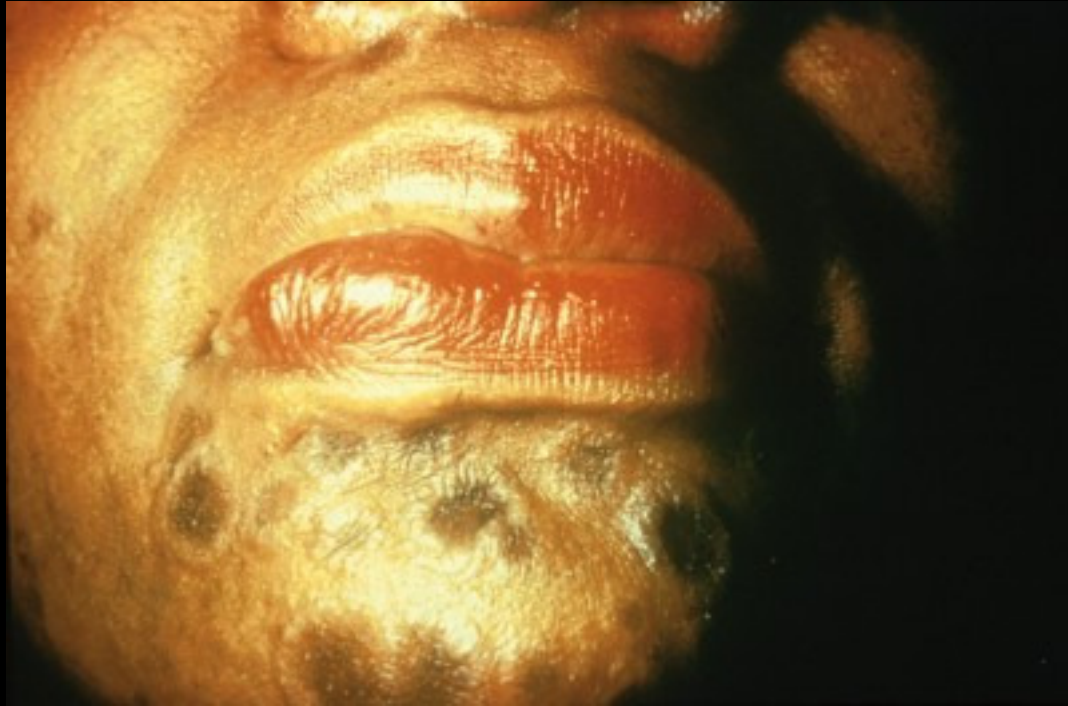

Secondary syphilis



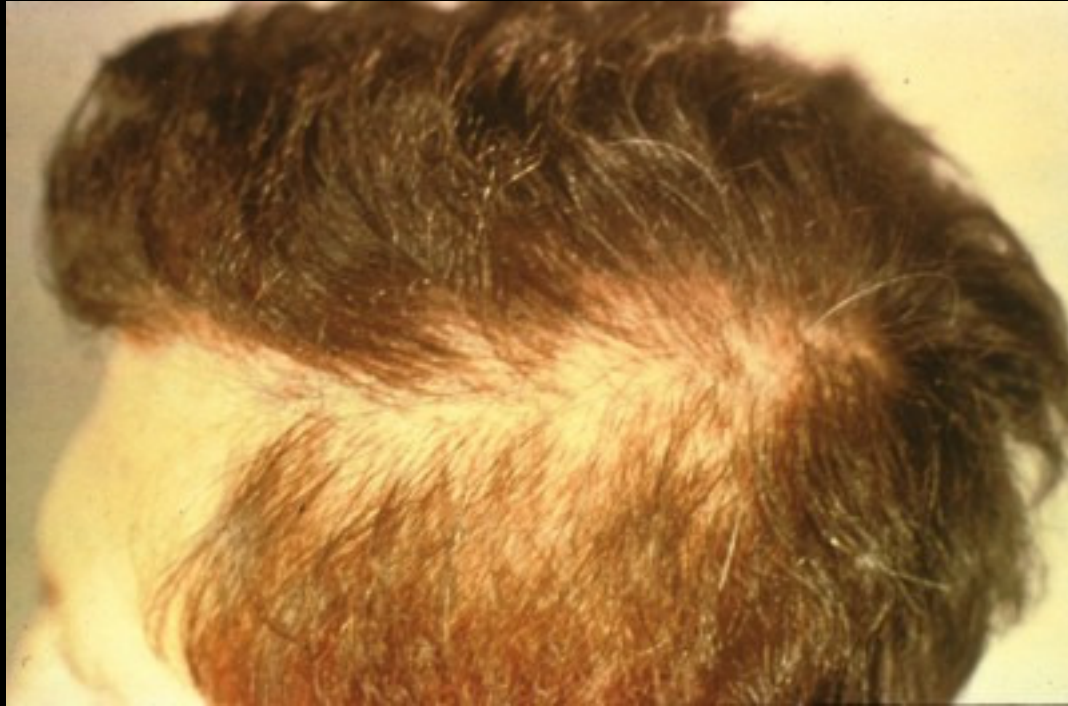

Secondary syphilis - alopecia



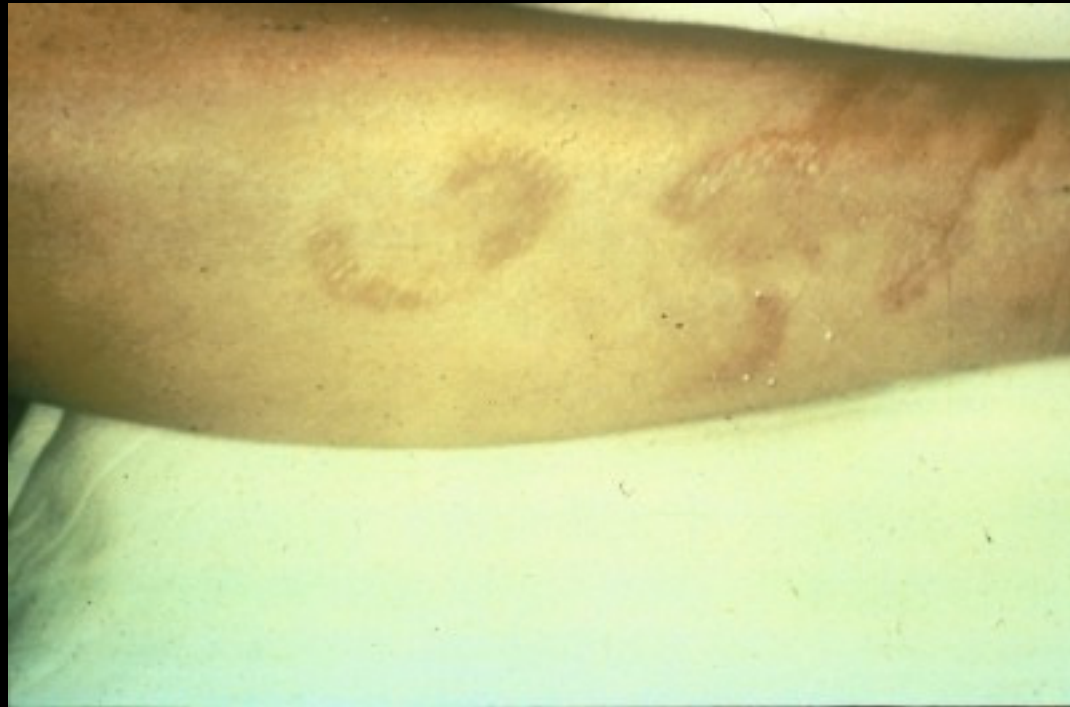

Late syphilis - serpiginous gummata of forearm



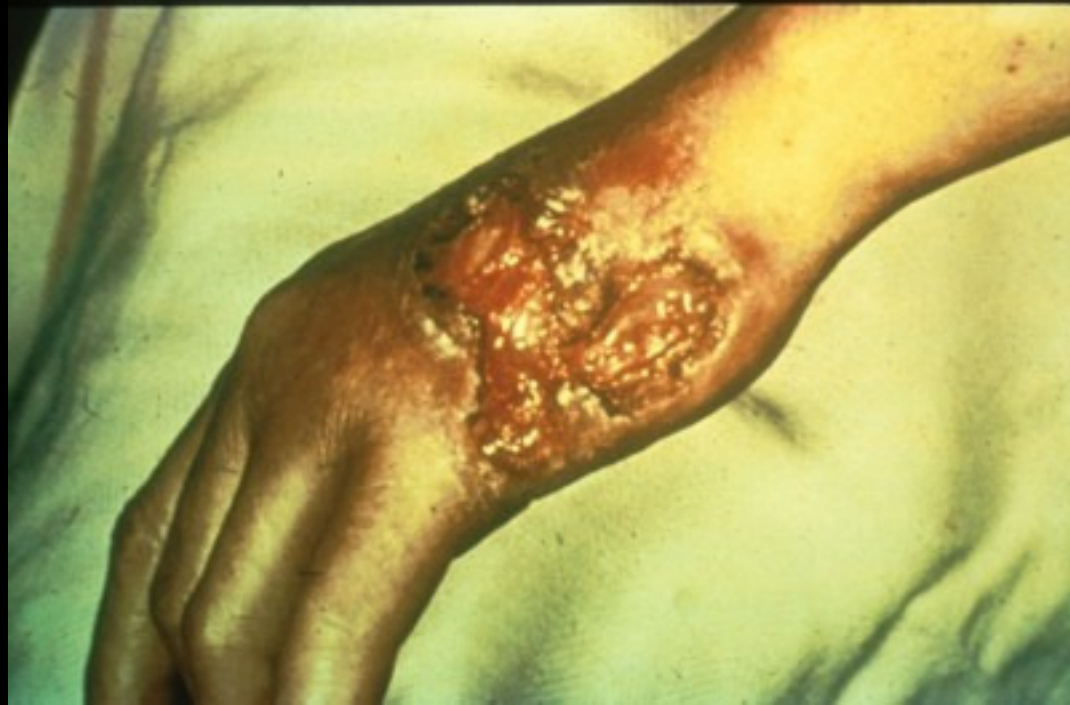

Late syphilis - ulcerating gumma



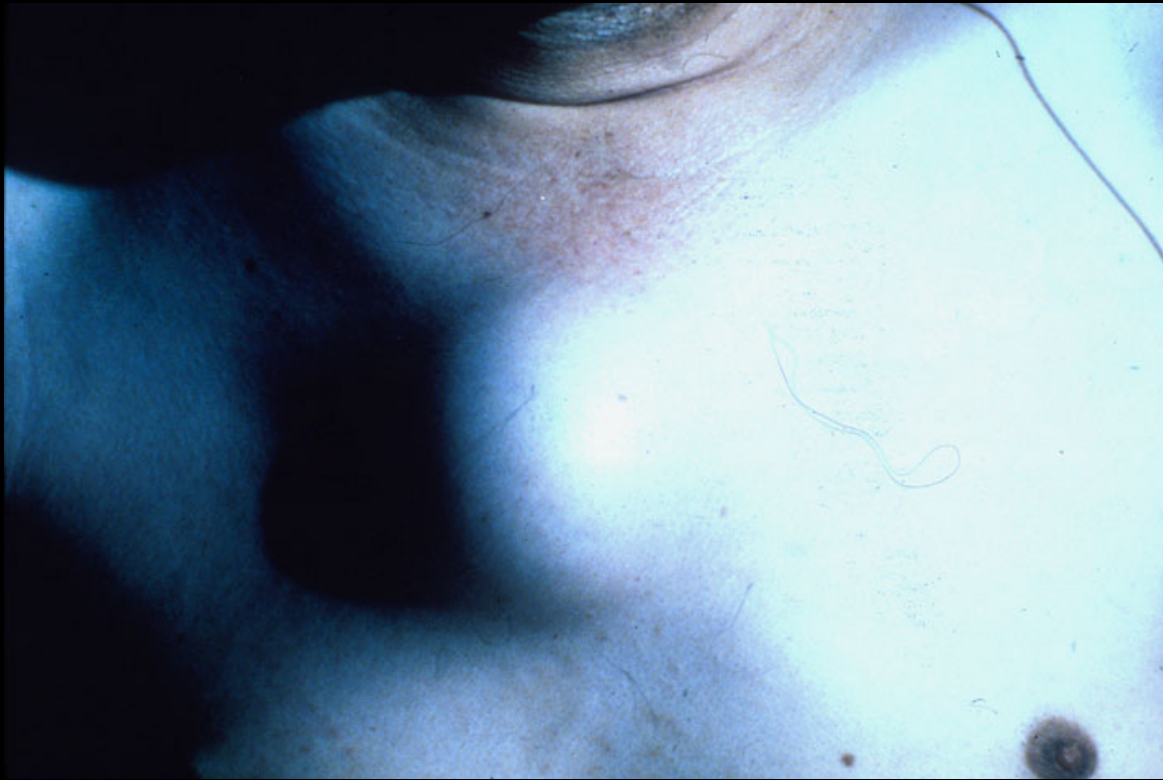

Cardiovascular syphilis - narrowing of the aorta



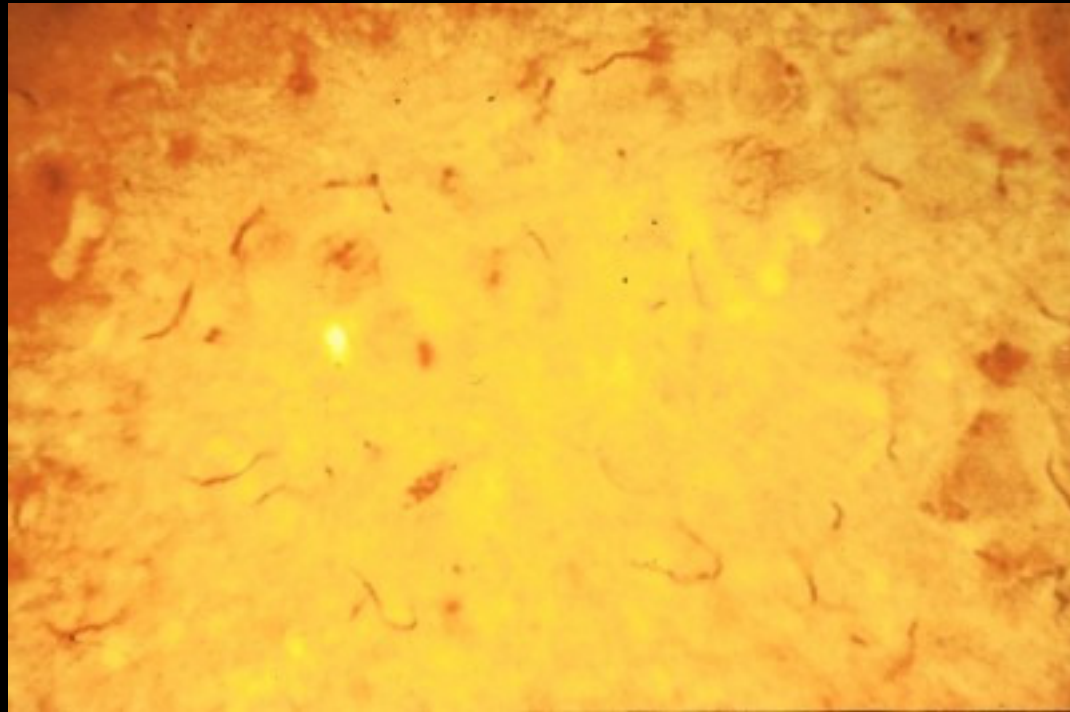

Neurosyphilis - spirochetes in neural tissue



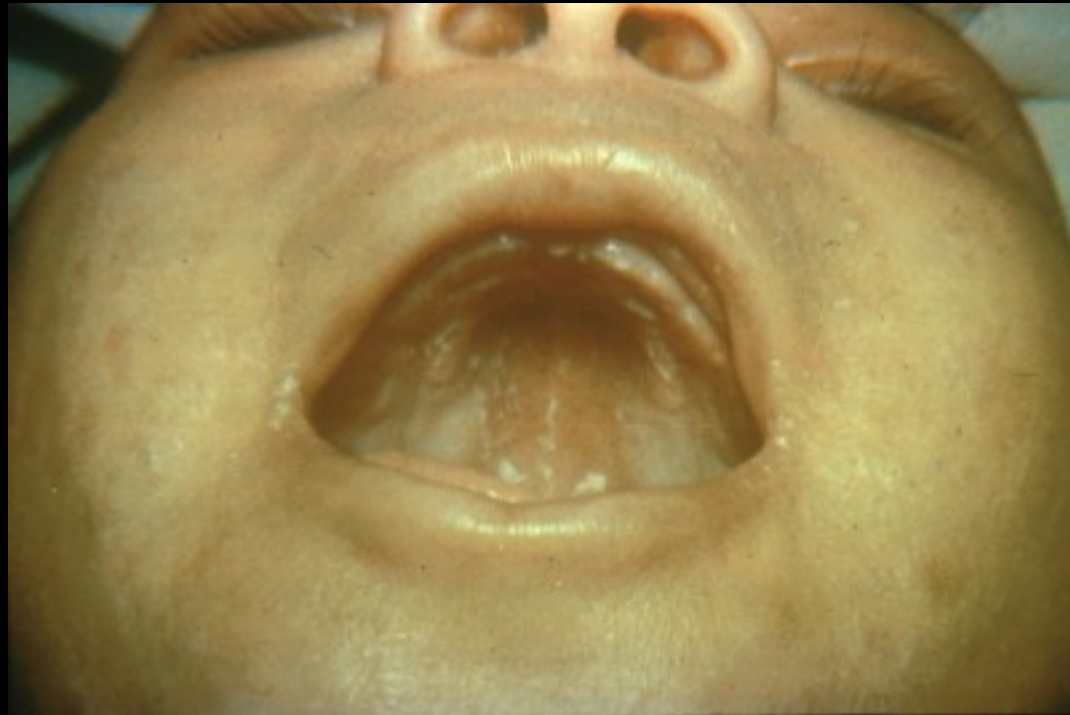

Congenital syphilis - mucous patches



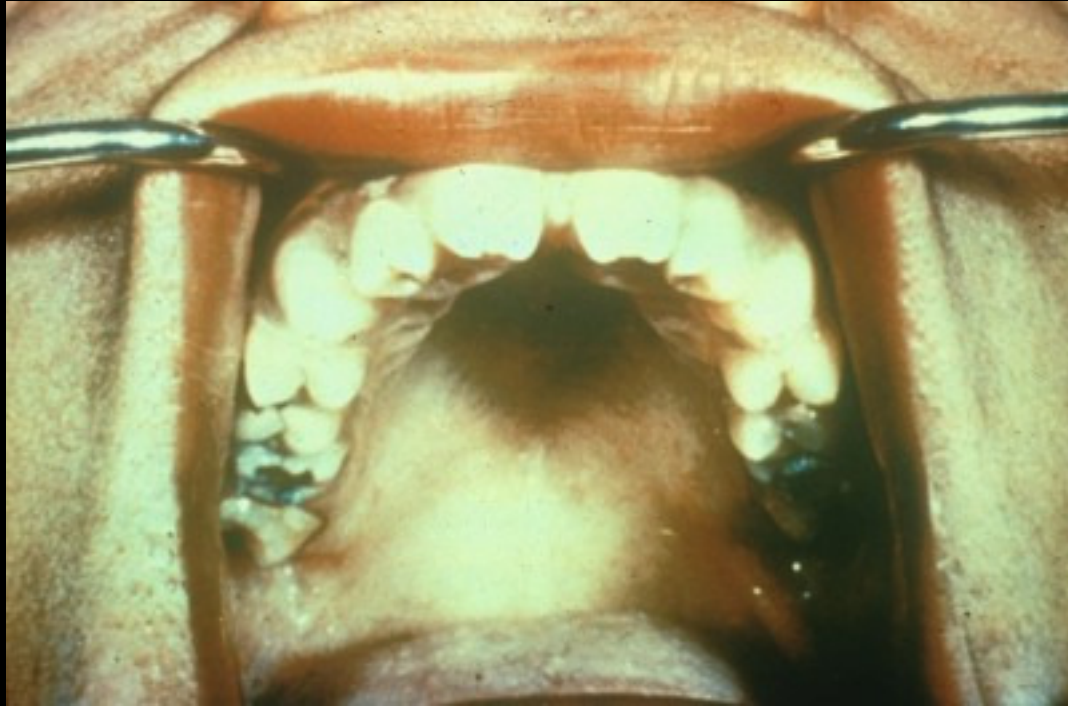

Congenital syphilis - - Hutchinson's teeth



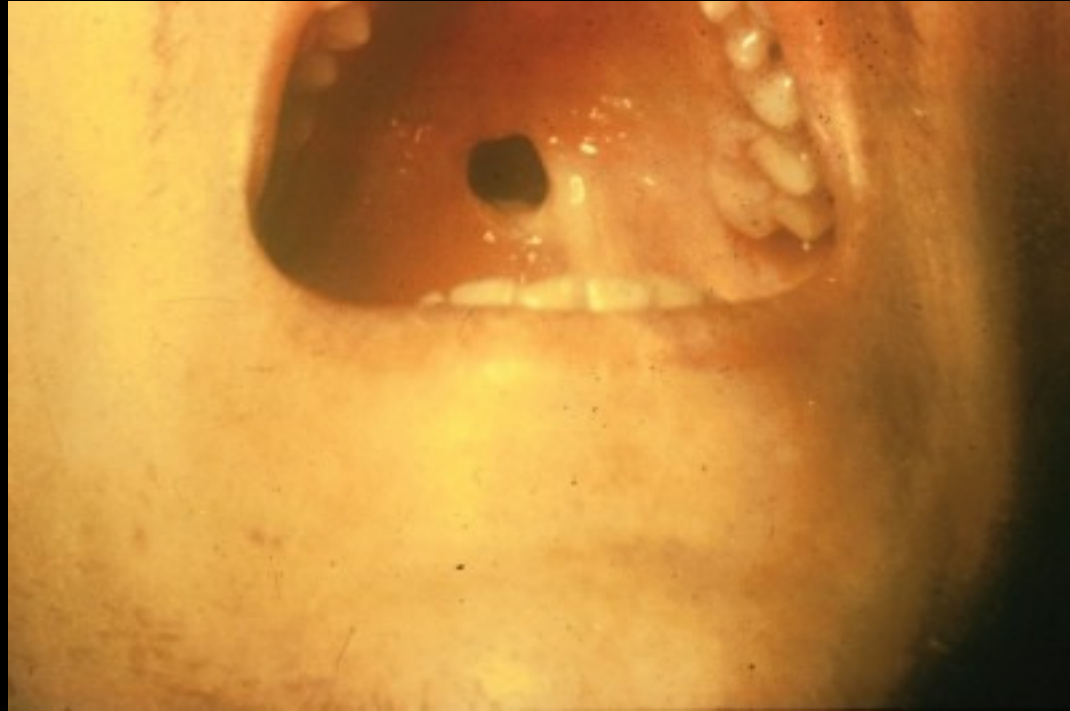

Congenital syphilis - perforation of palate

Herpes...
is forever... forever... forever...



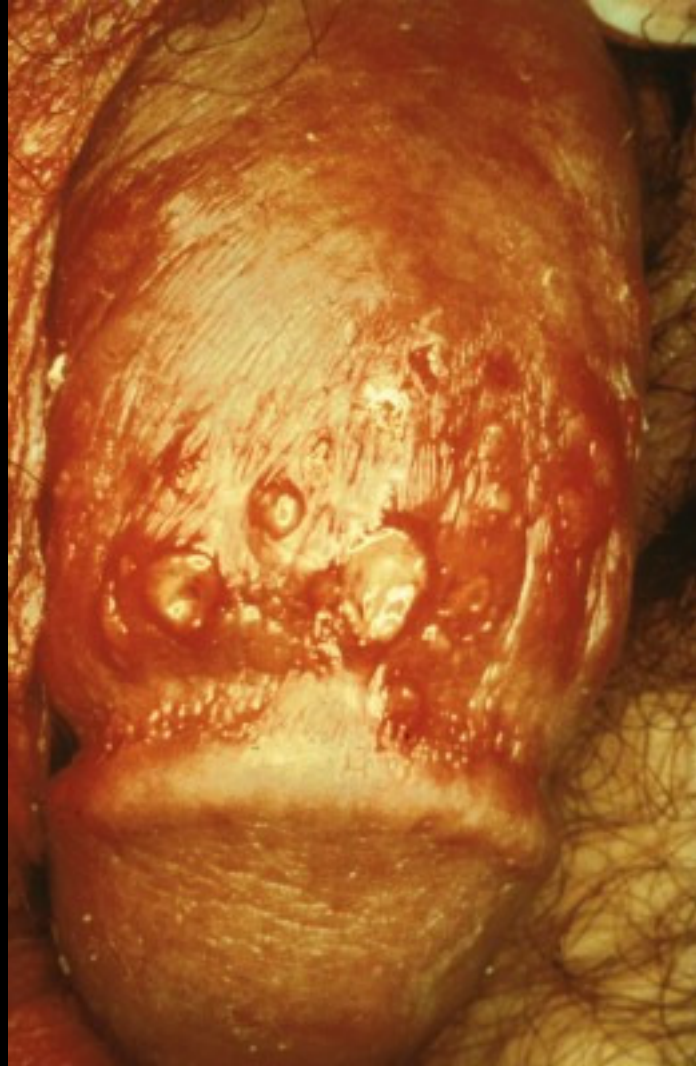

Primary herpes, male



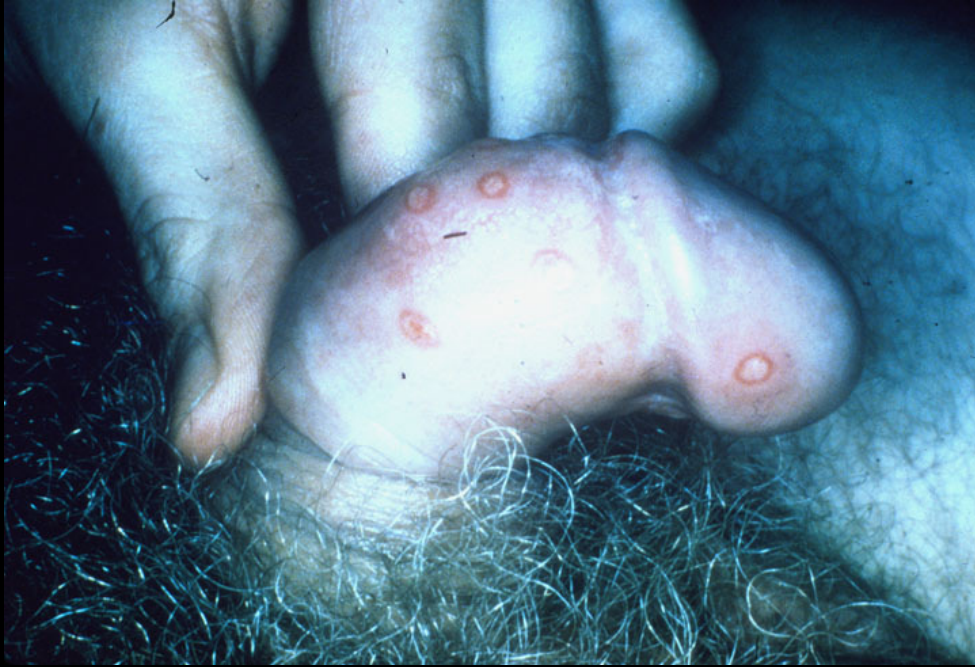

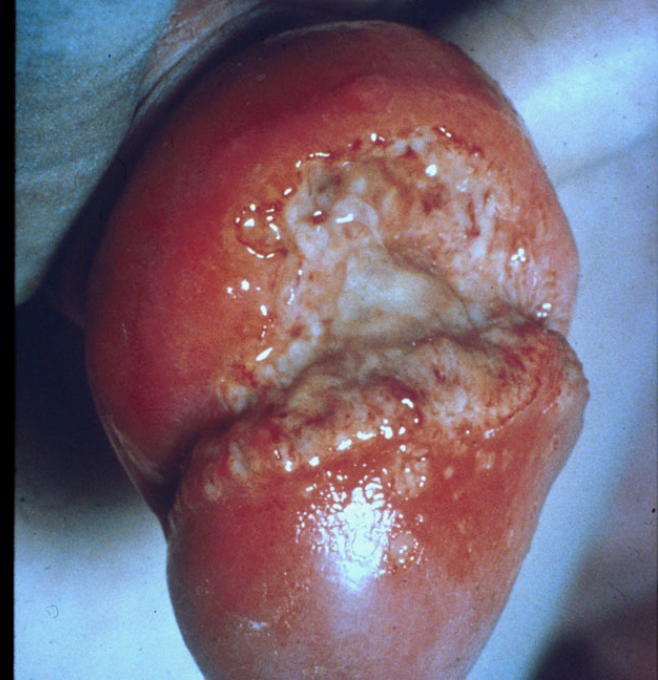

Primary herpes, male



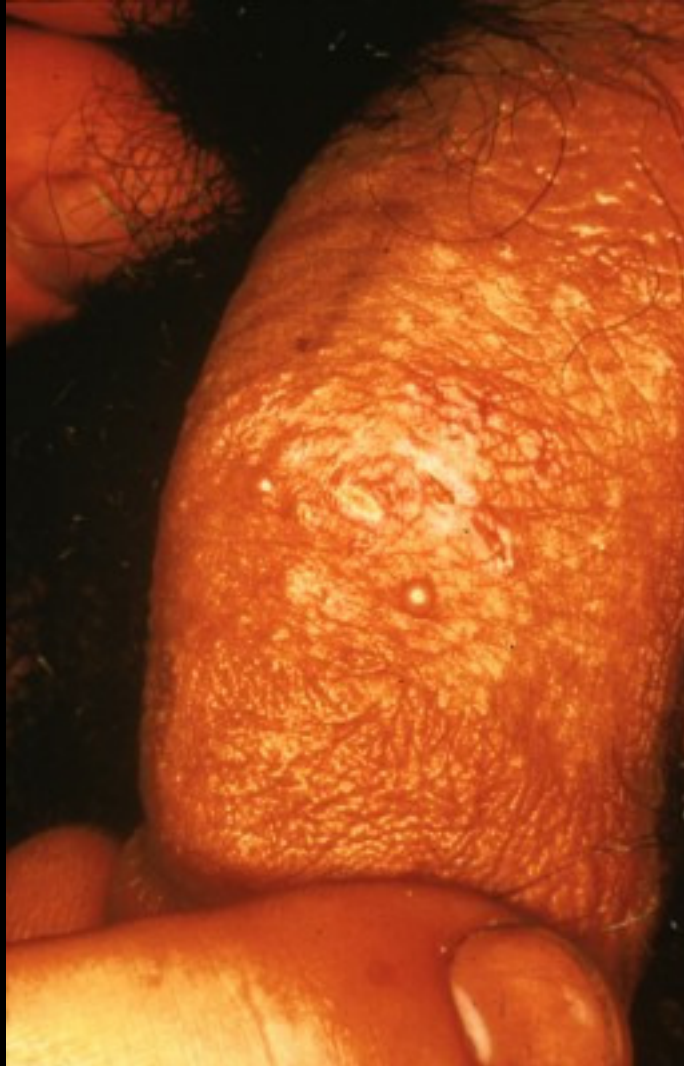

Recurrent herpes, male



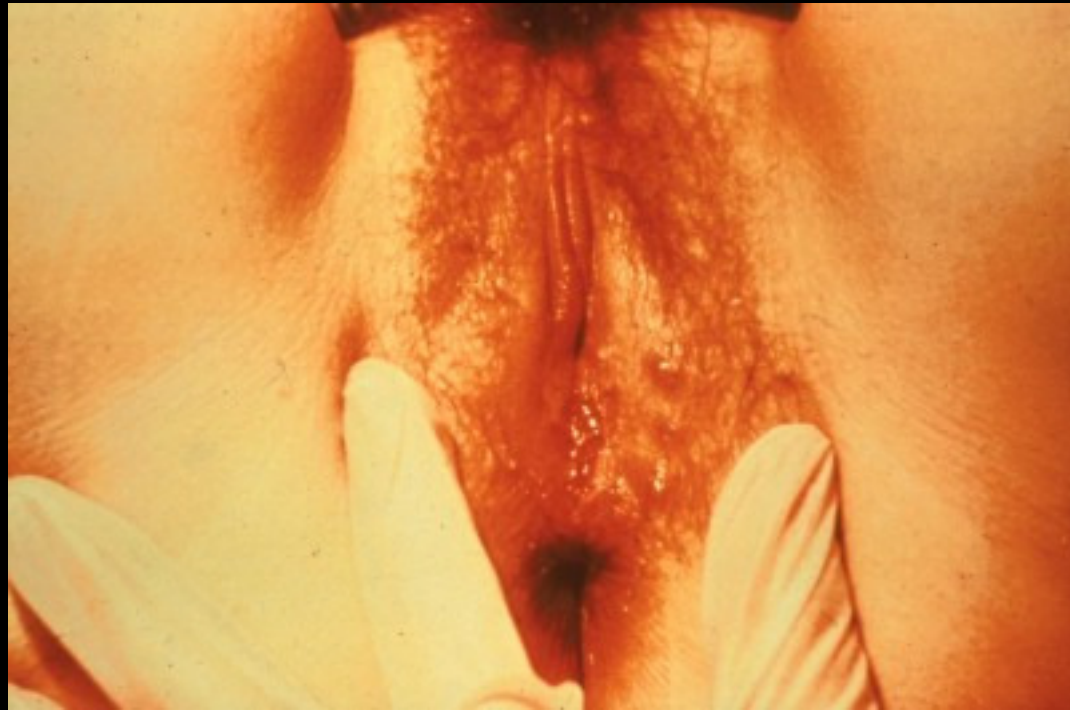

Herpes, female



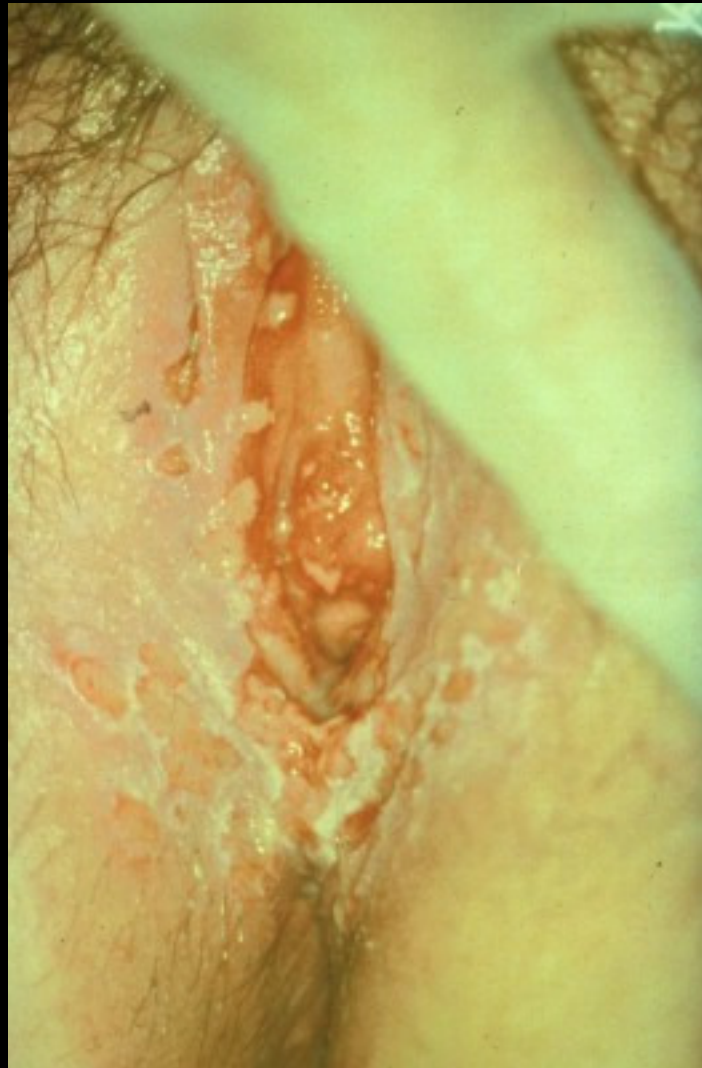

Primary herpes, female



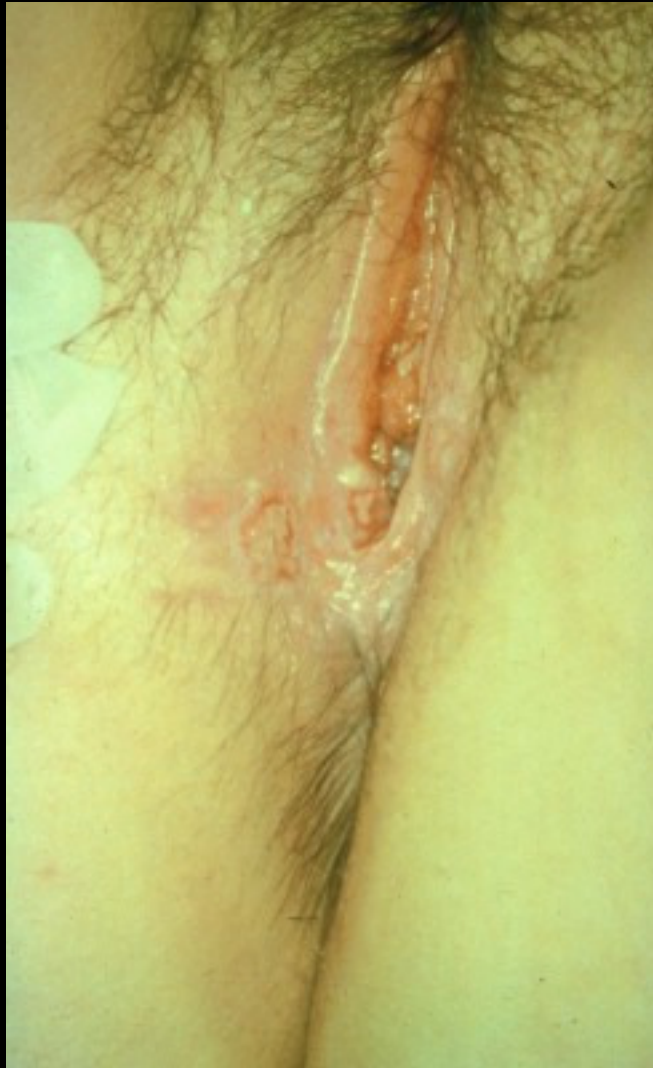

Same patient, four days later



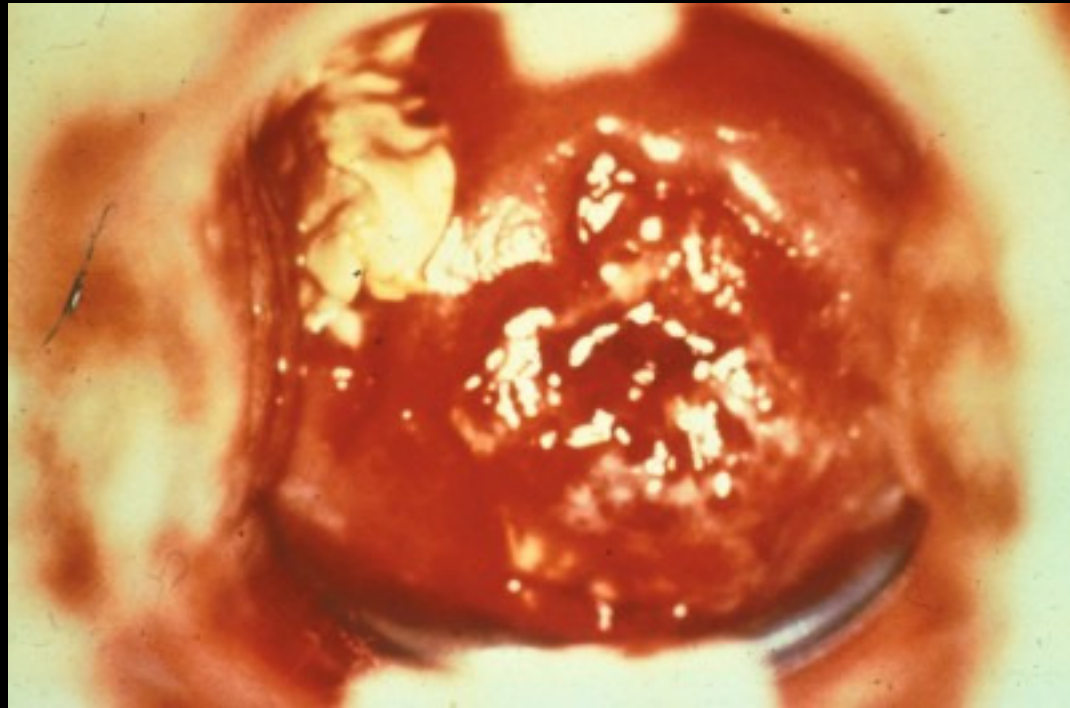

Herpes cervicitis

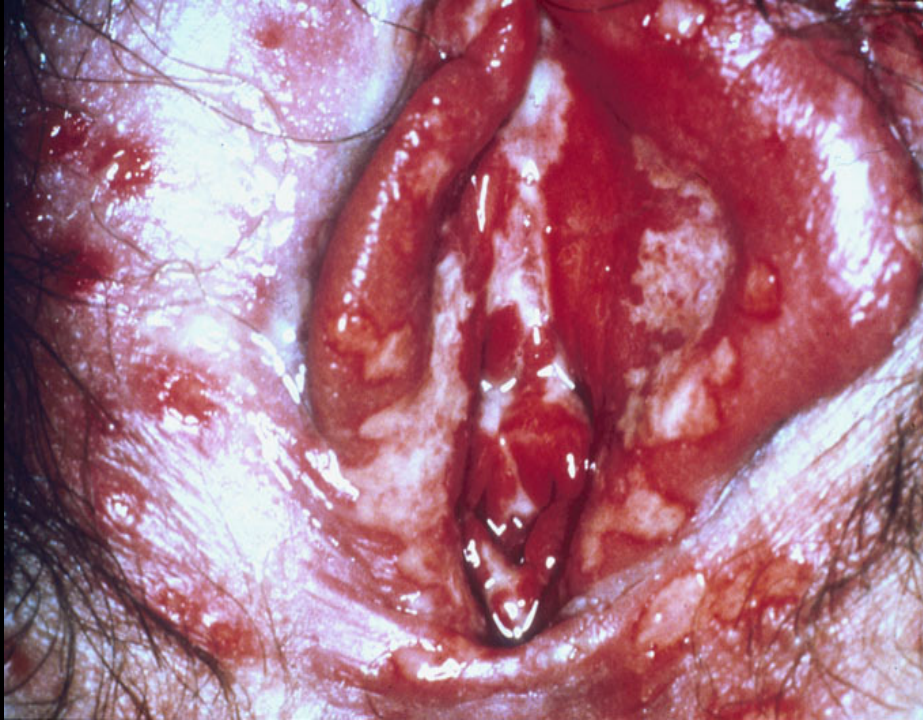

Primary herpes, female

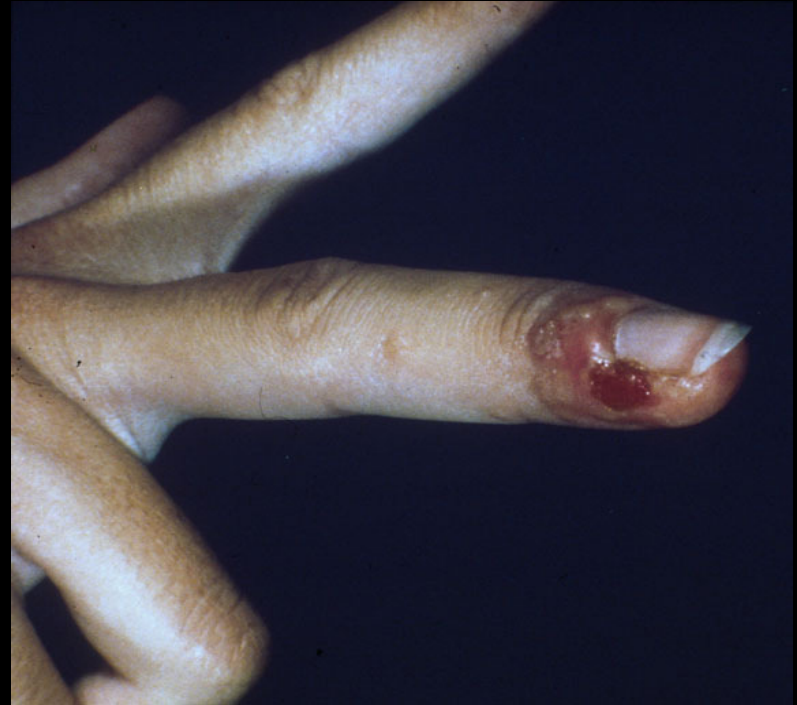

Herpes whitlow

Chancroid
Painful ulcers...
Haemophilus ducreyi



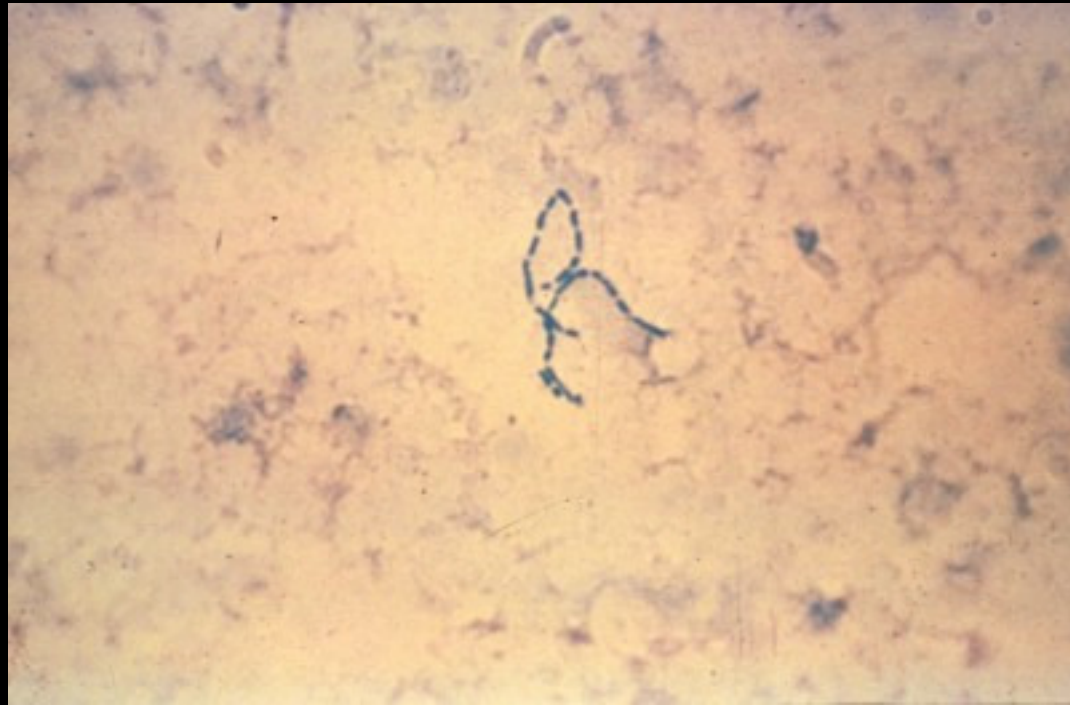

Chancroid - gram stain of *H. ducreyi*



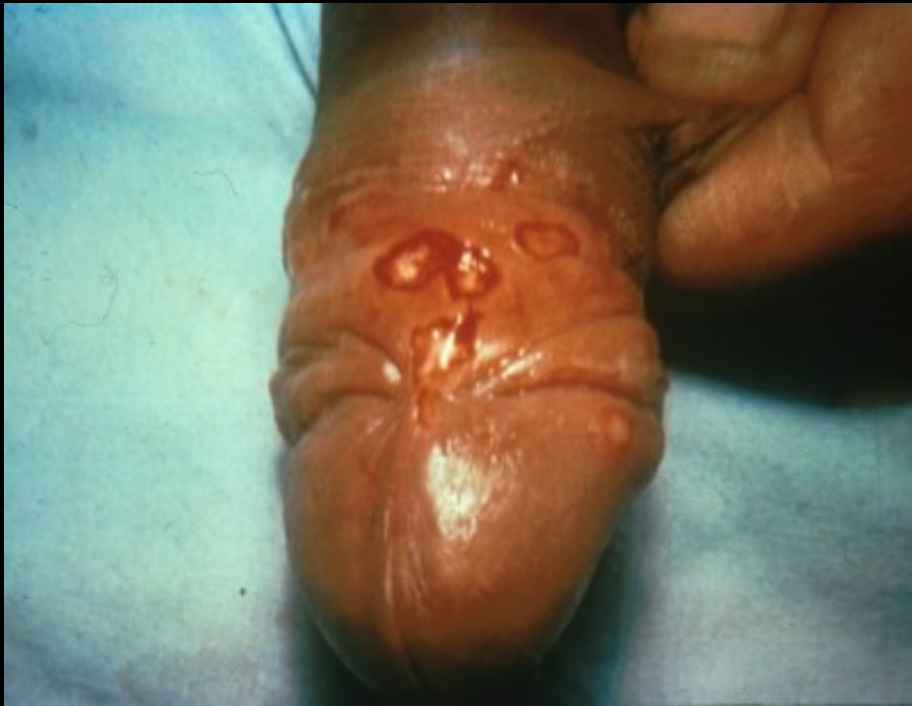

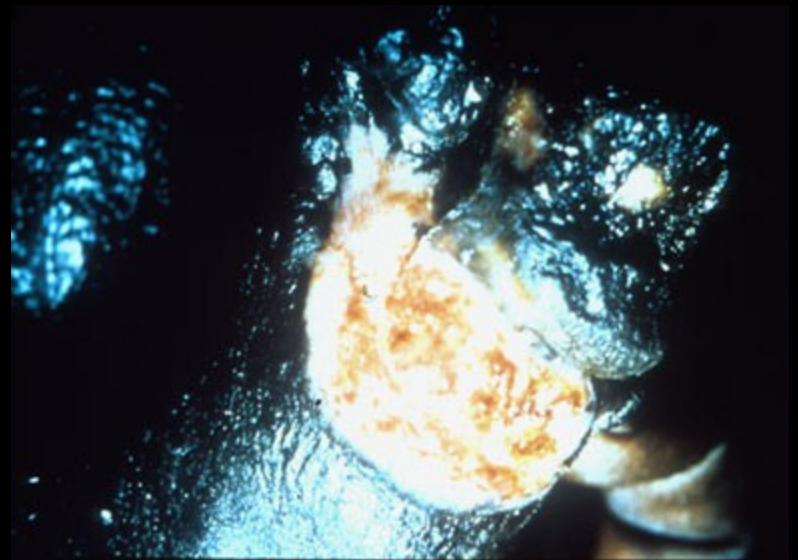

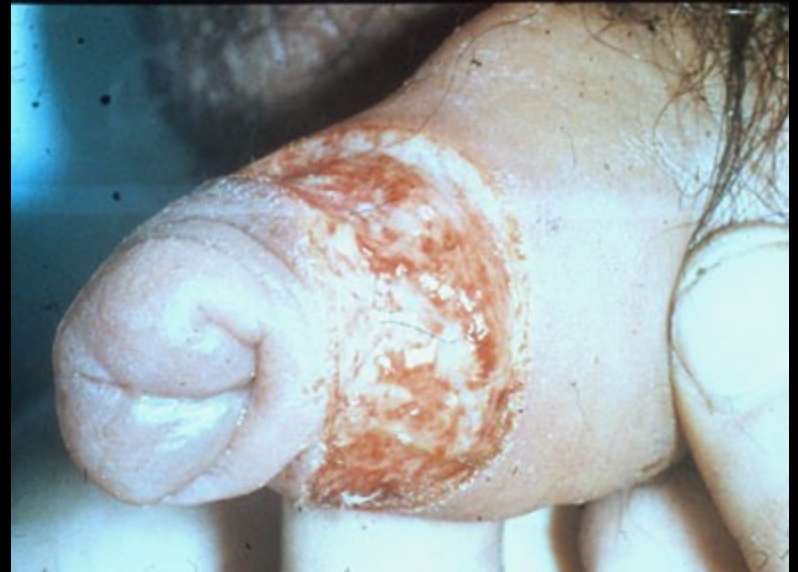

Chancroid ulcers

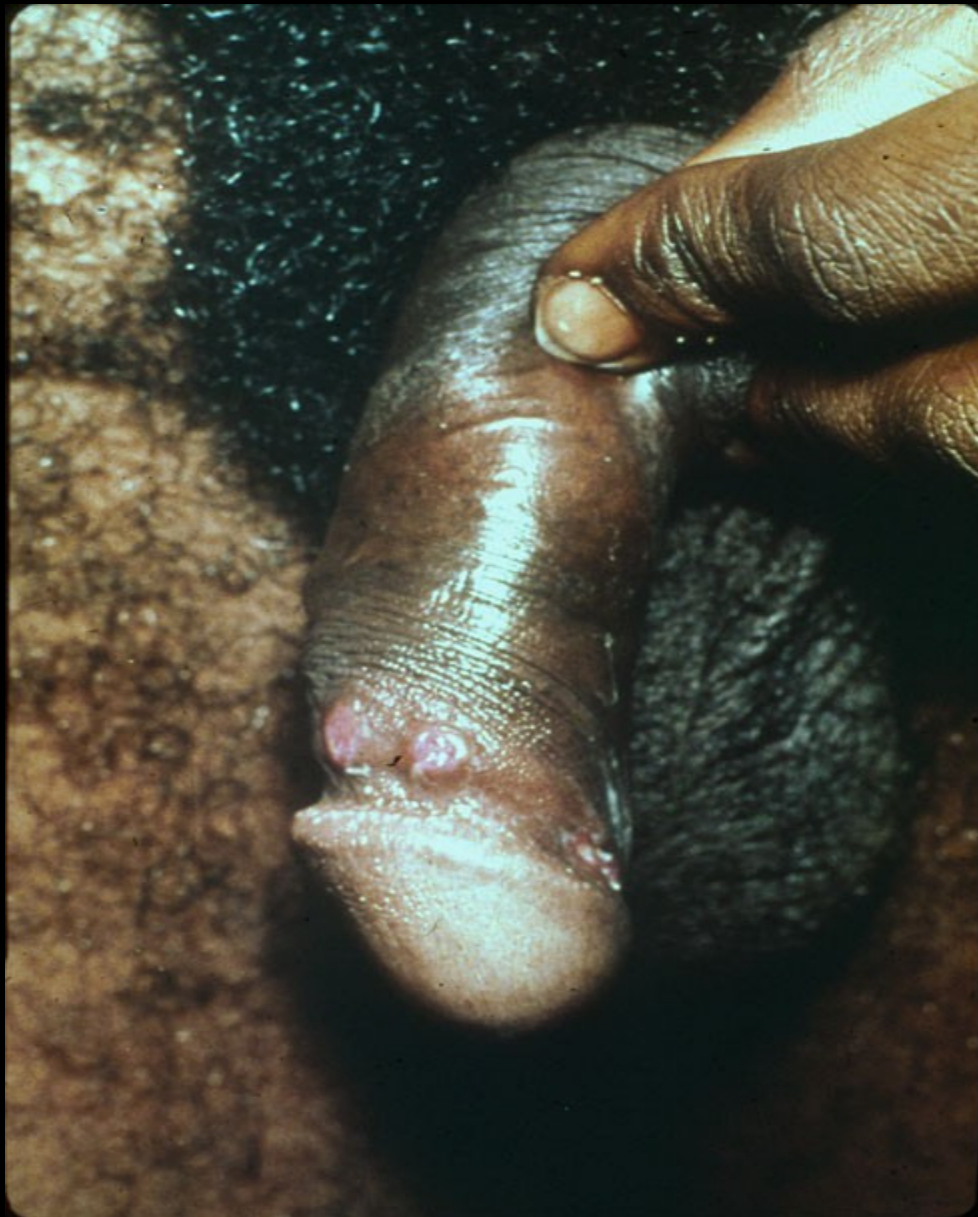

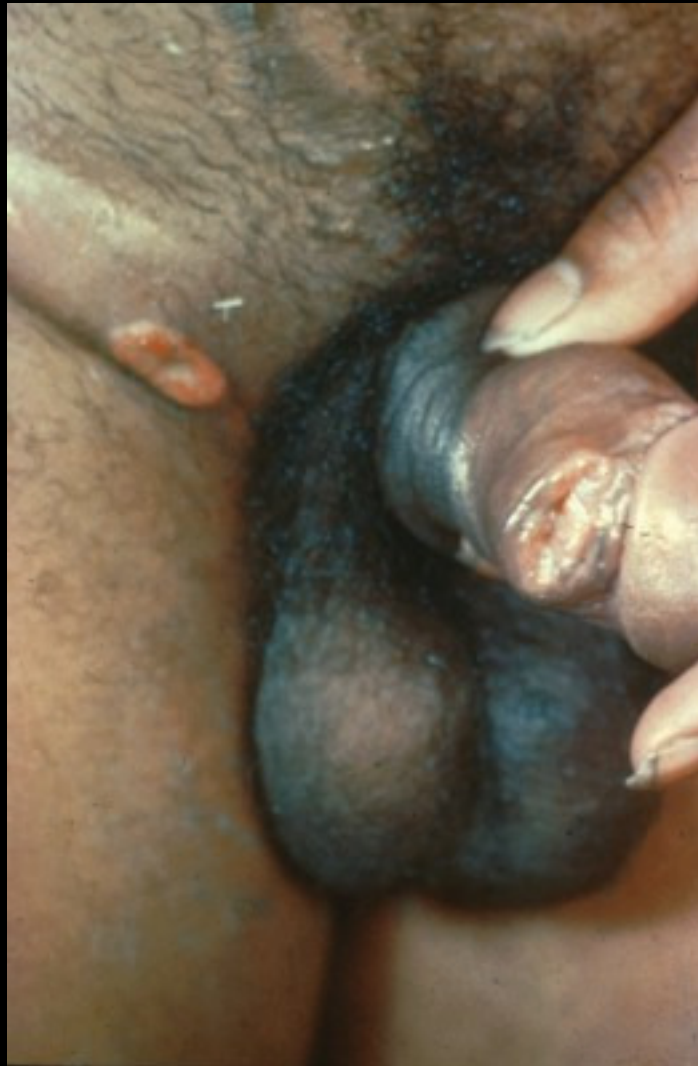

Chancroid Male - regional adenopathy



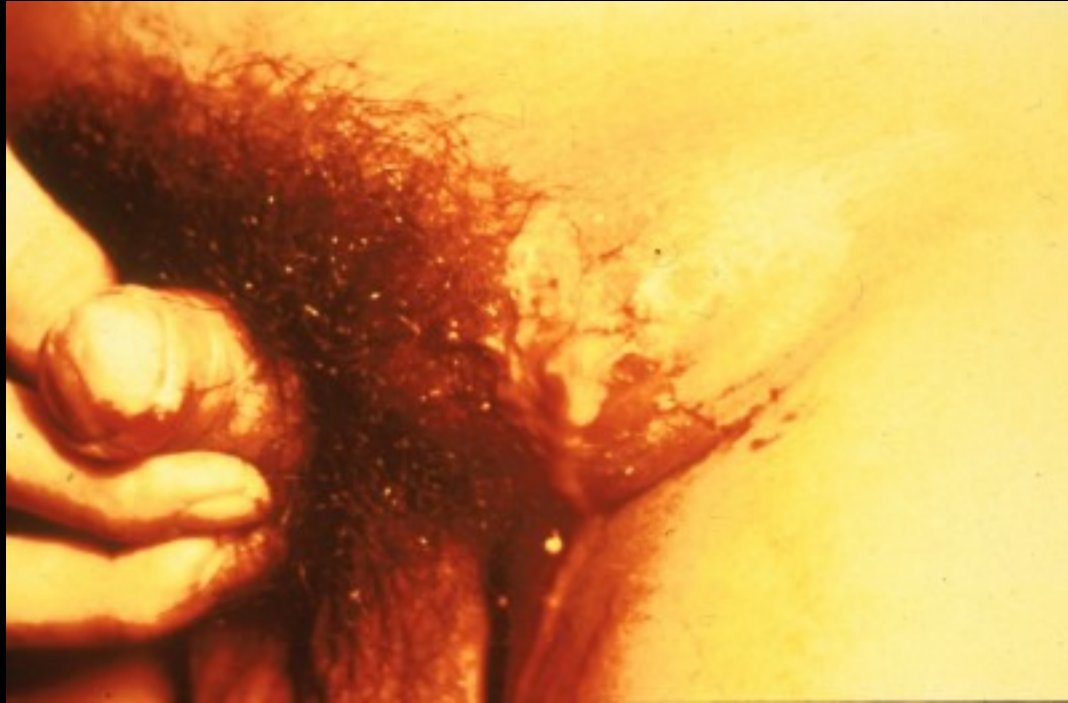

Chancroid - ruptured node

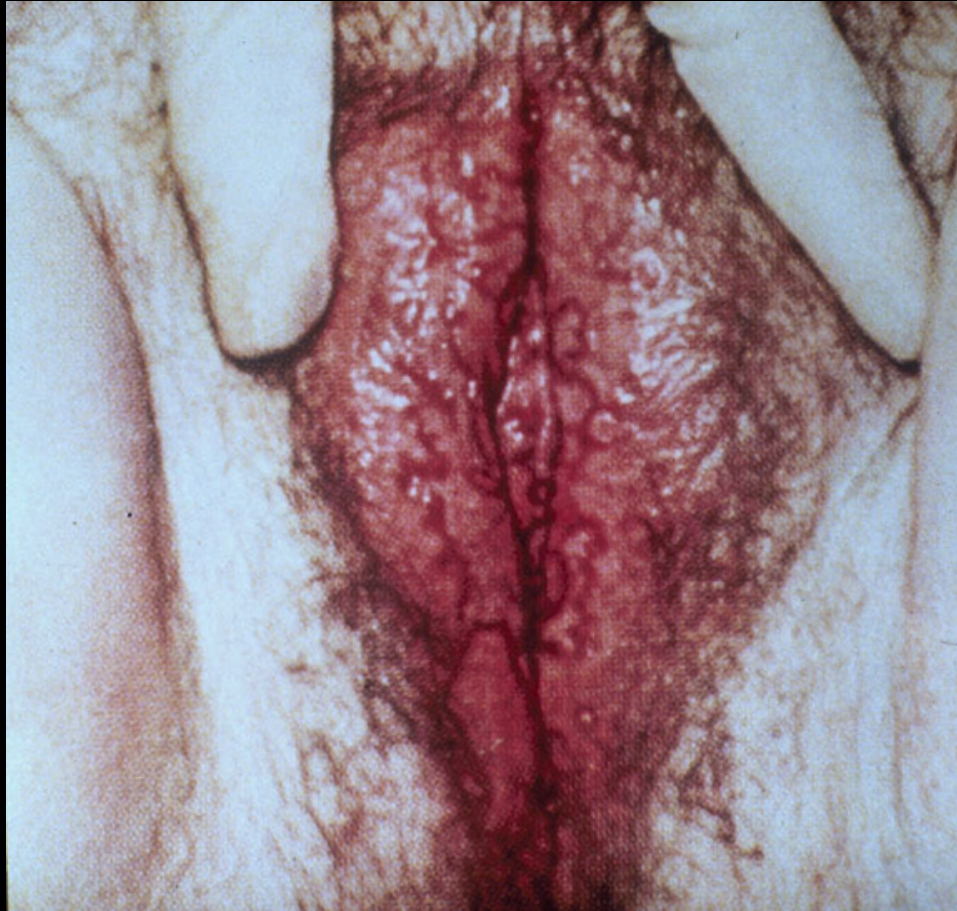

Chancroid of the vulva

Condyloma acuminata
HPV
Genital Warts



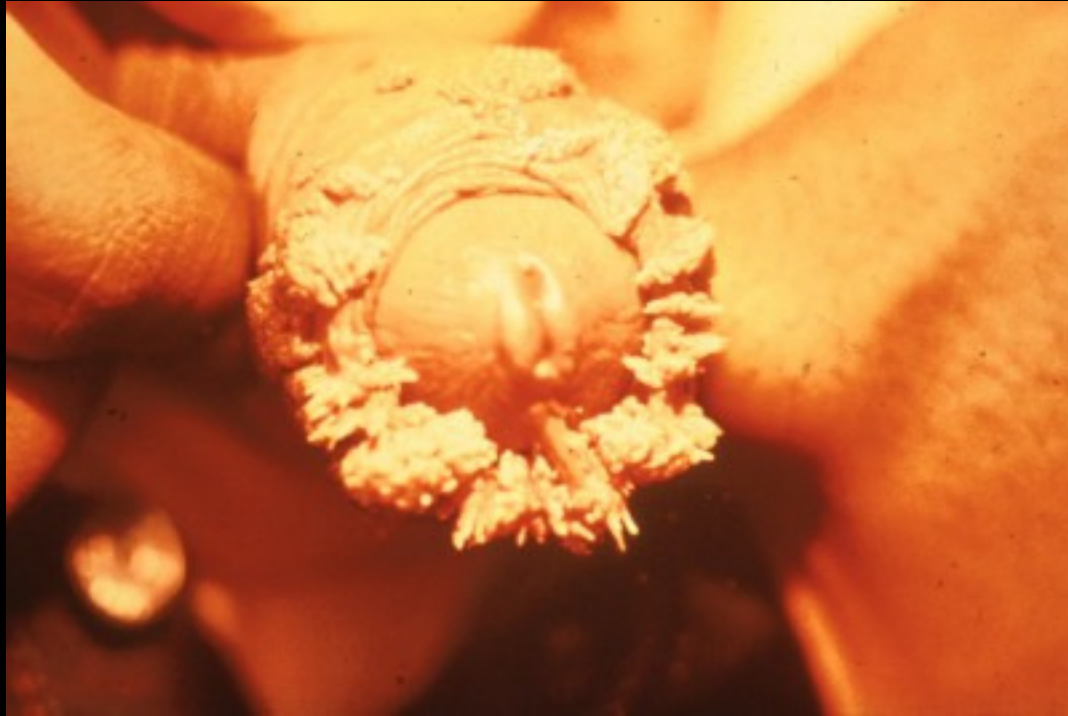

Genital Warts, penile



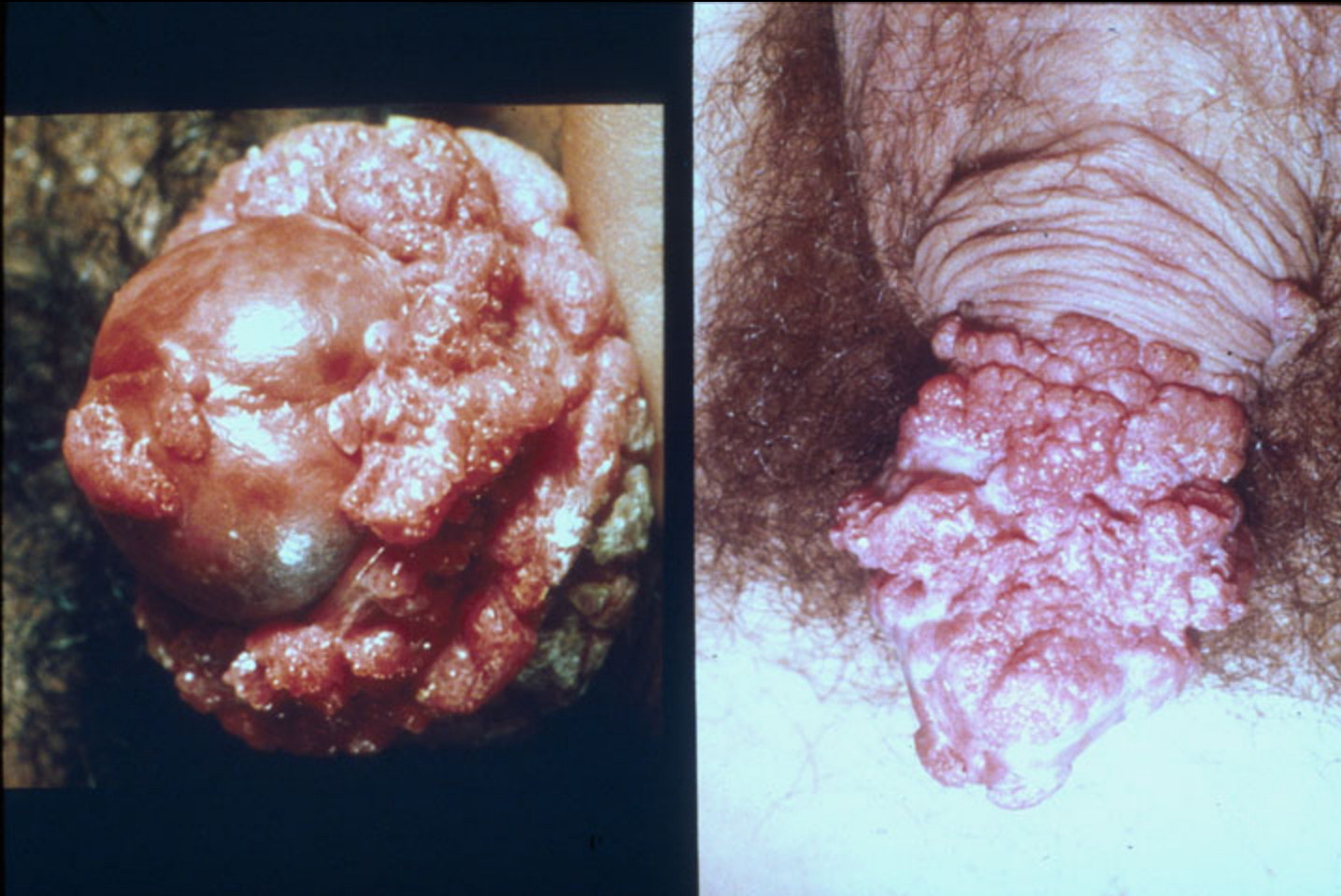

Genital Warts, penile



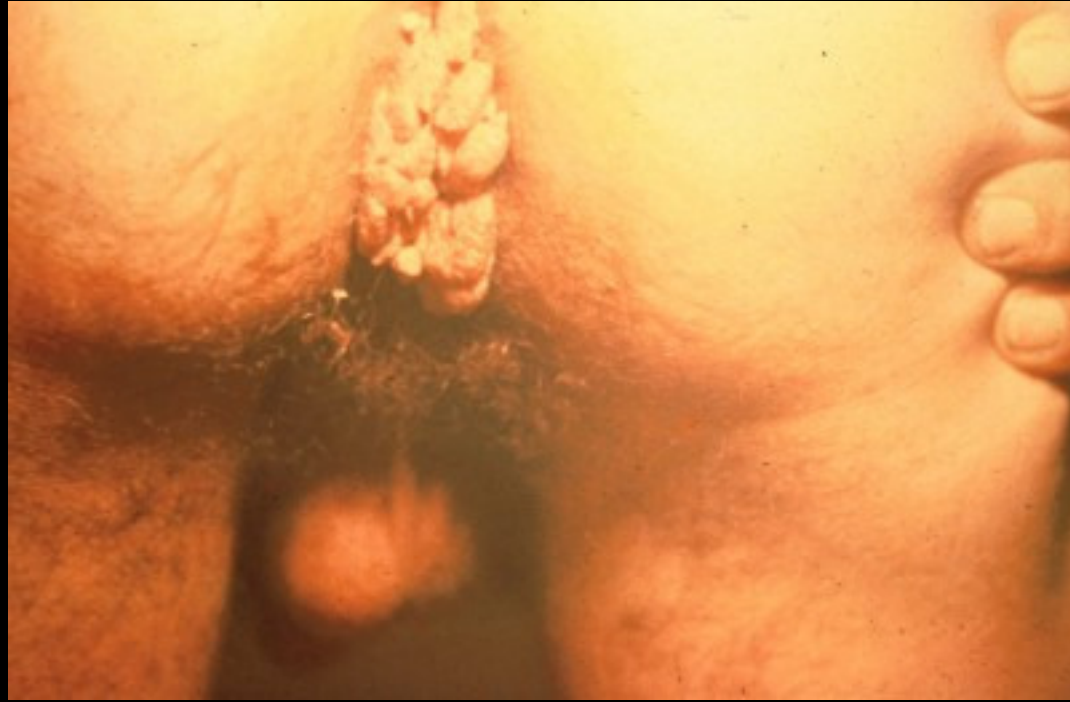

Genital Warts, anal



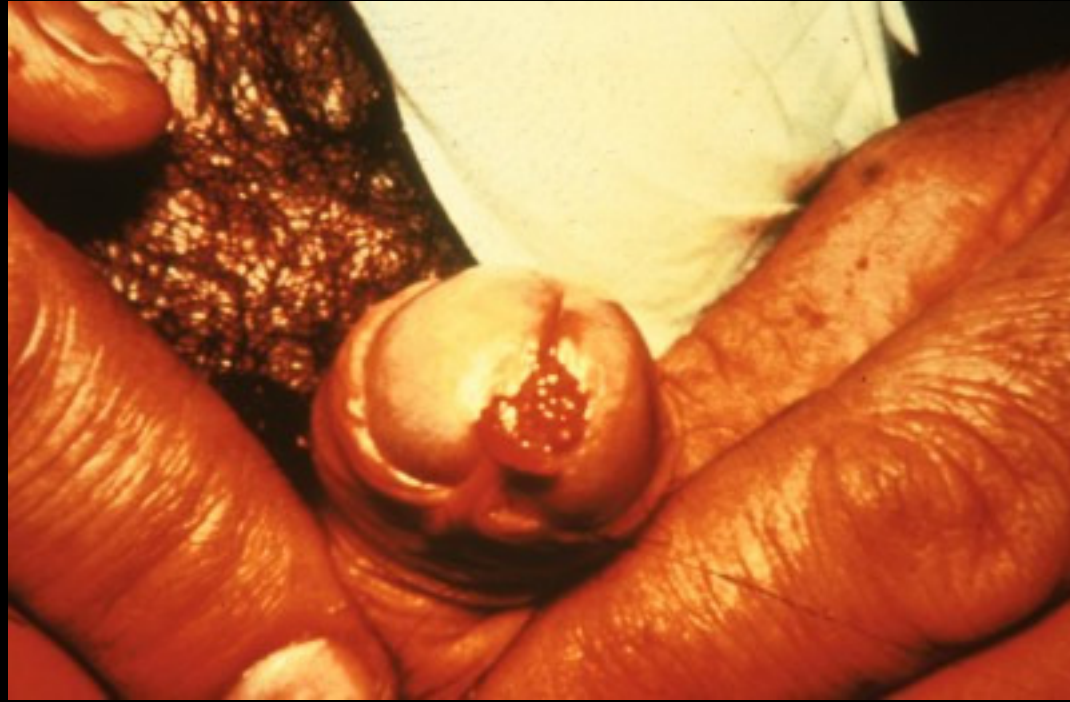

Genital Warts, meatal



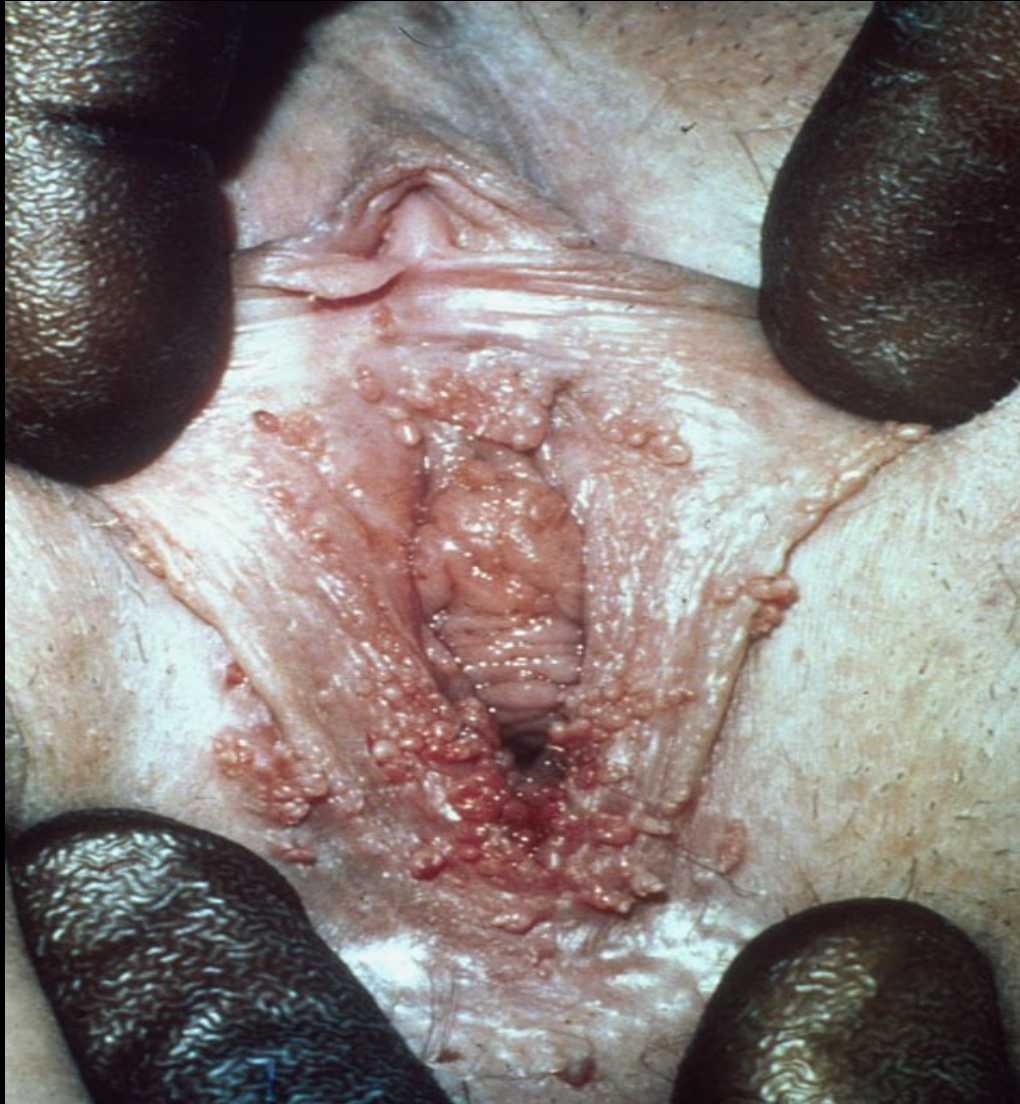

Genital Warts, vagina



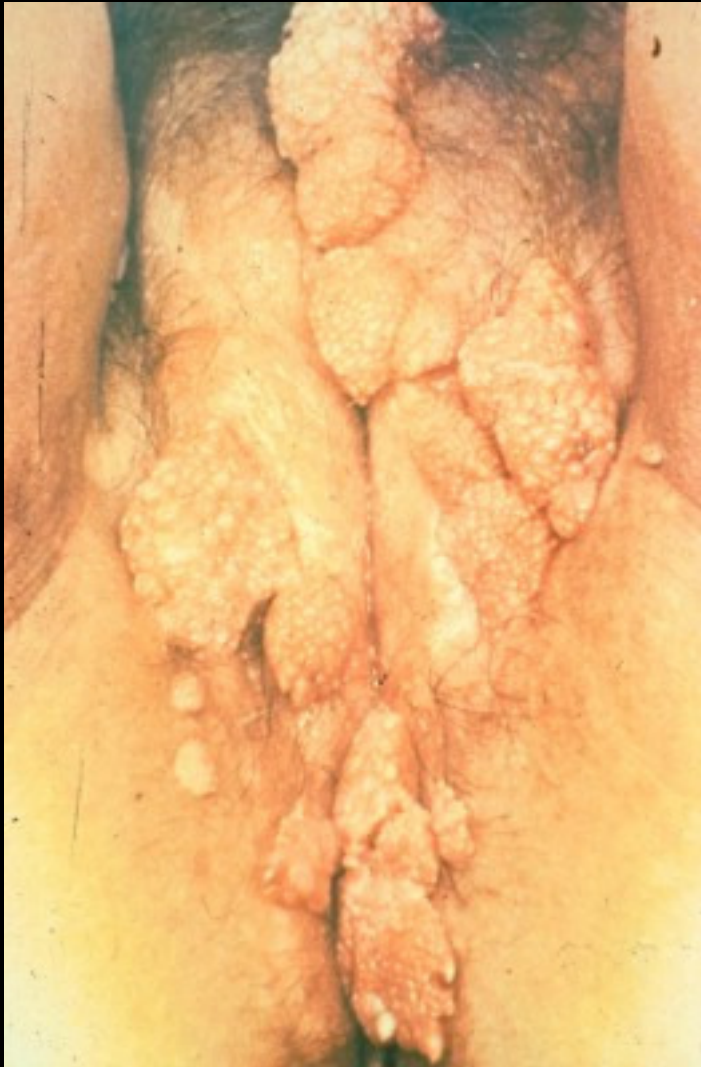

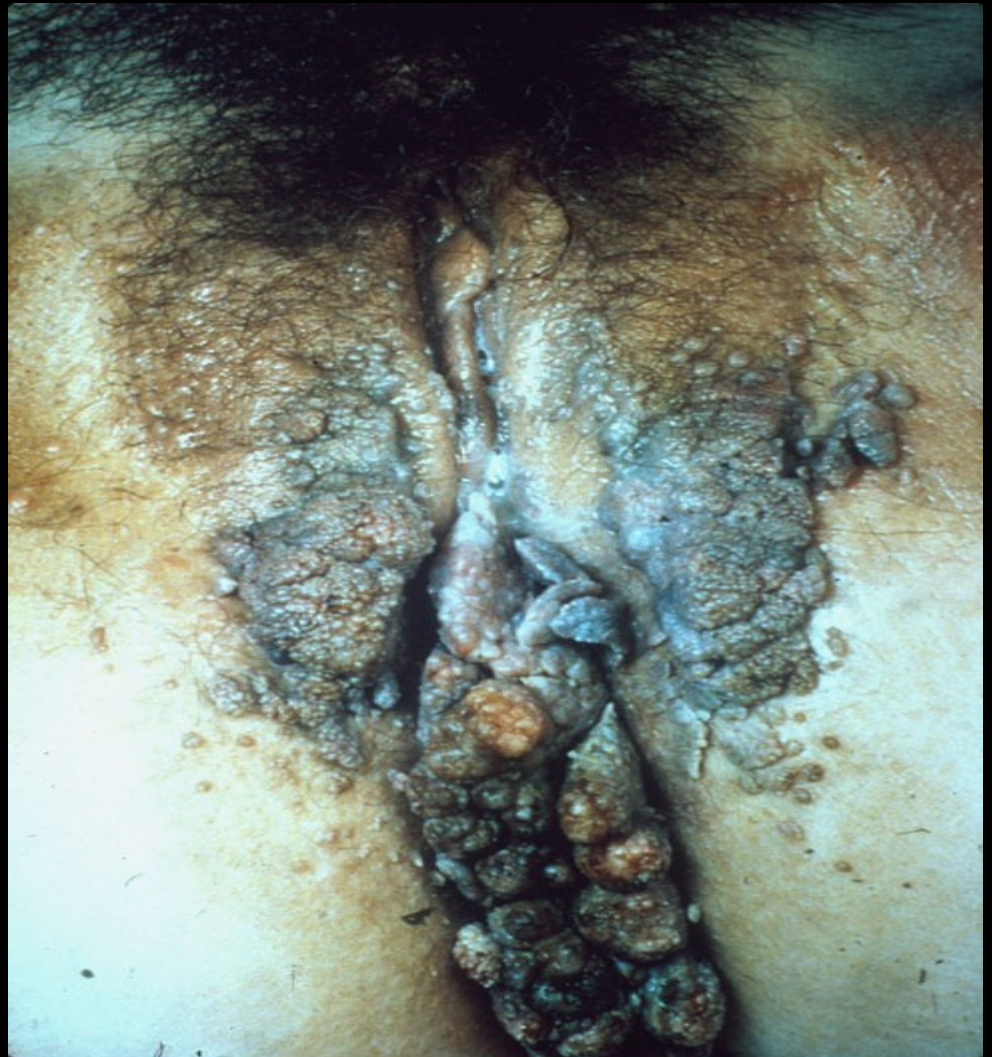

Genital Warts, vulva

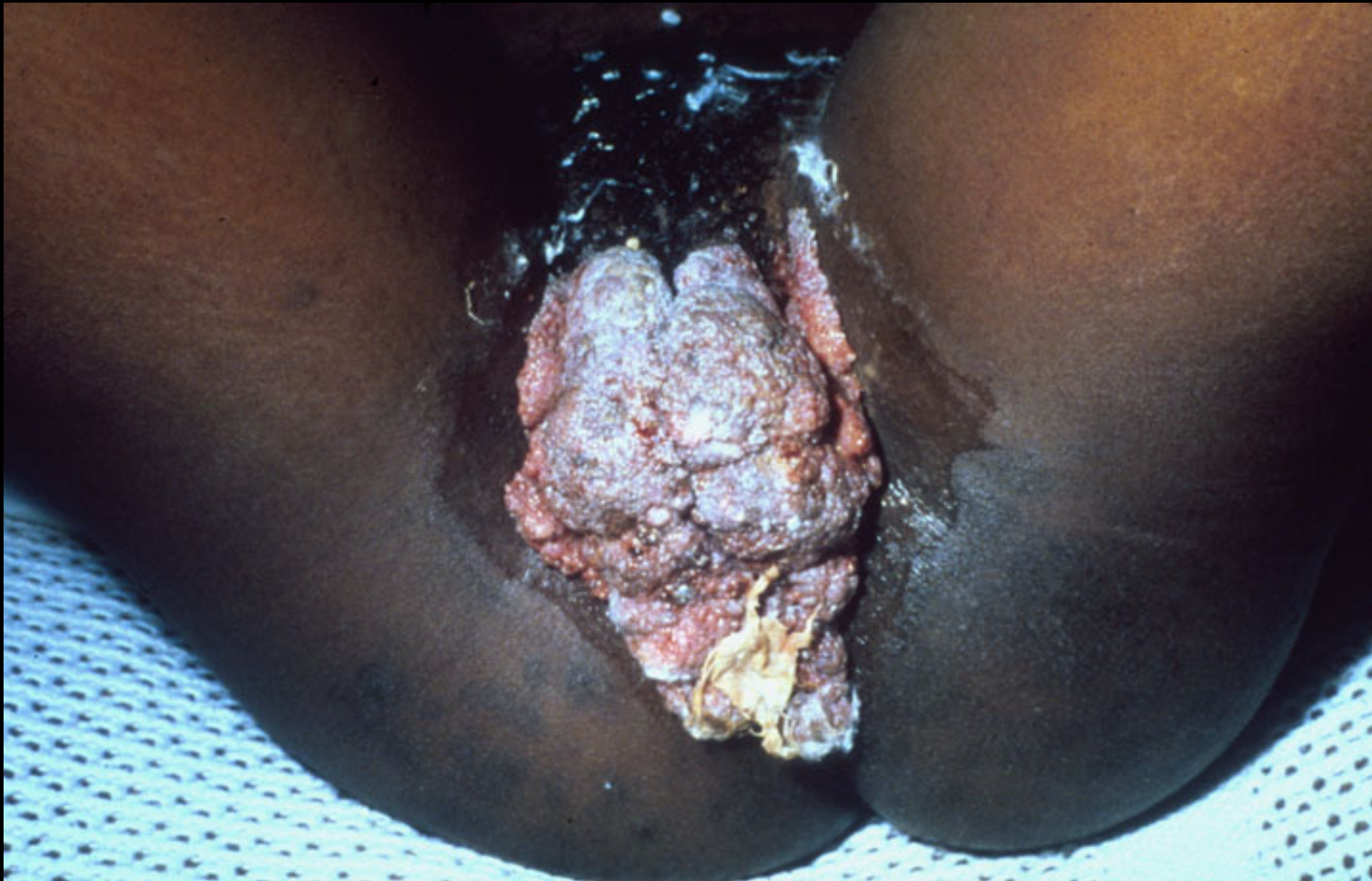

Genital warts enlarge during pregnancy



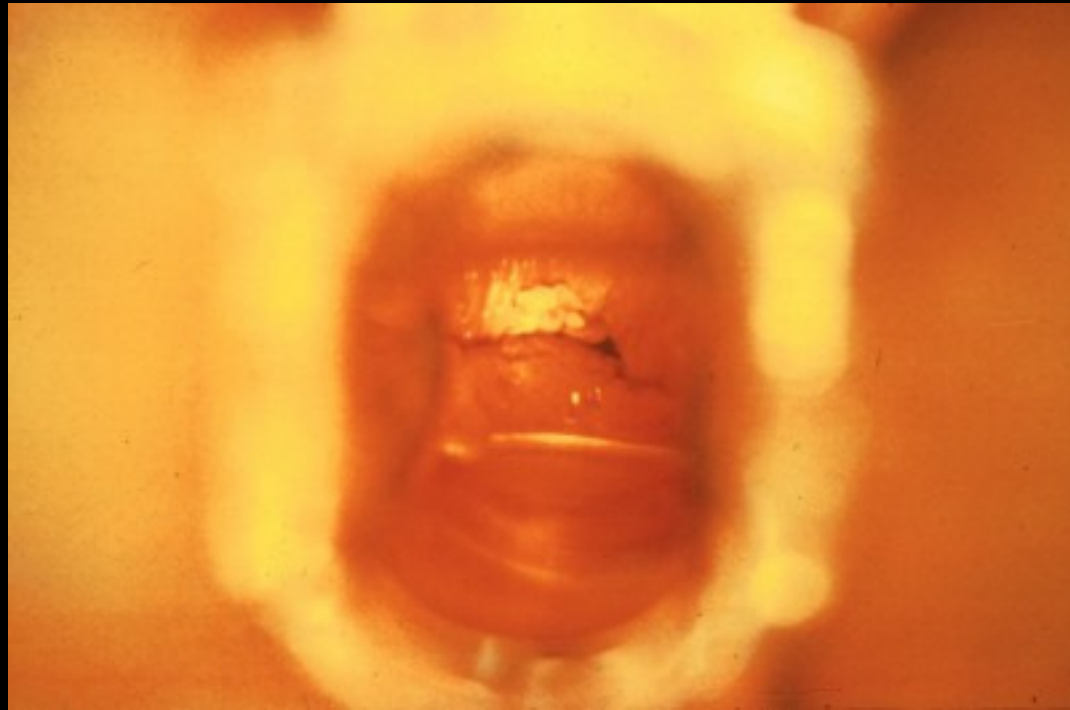

Genital Warts, vaginal wall

Trichomonas vaginalis
Protozoan flagellates
Vaginal discharge disease

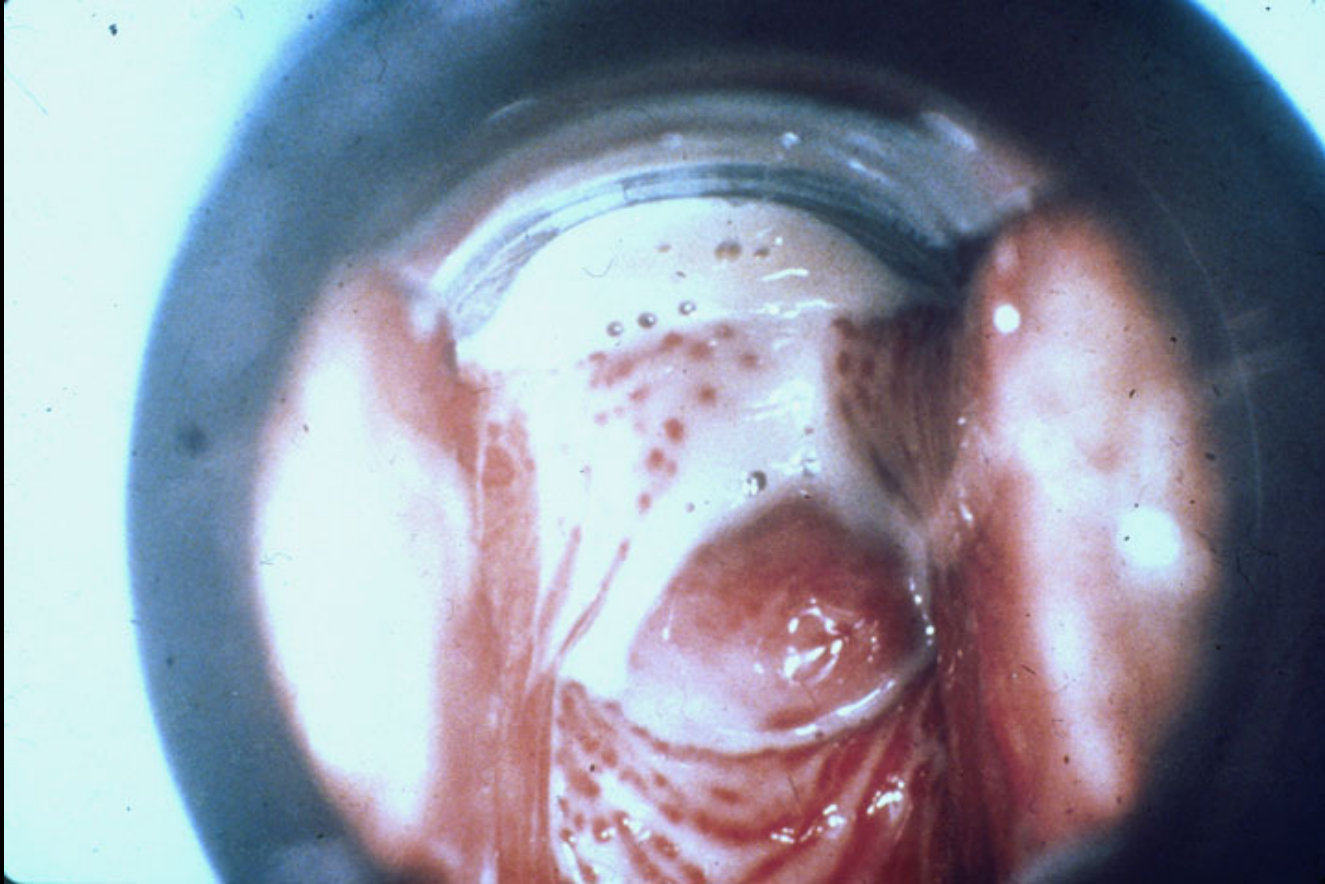

Trichomonas vaginalis

Lice and Scabies



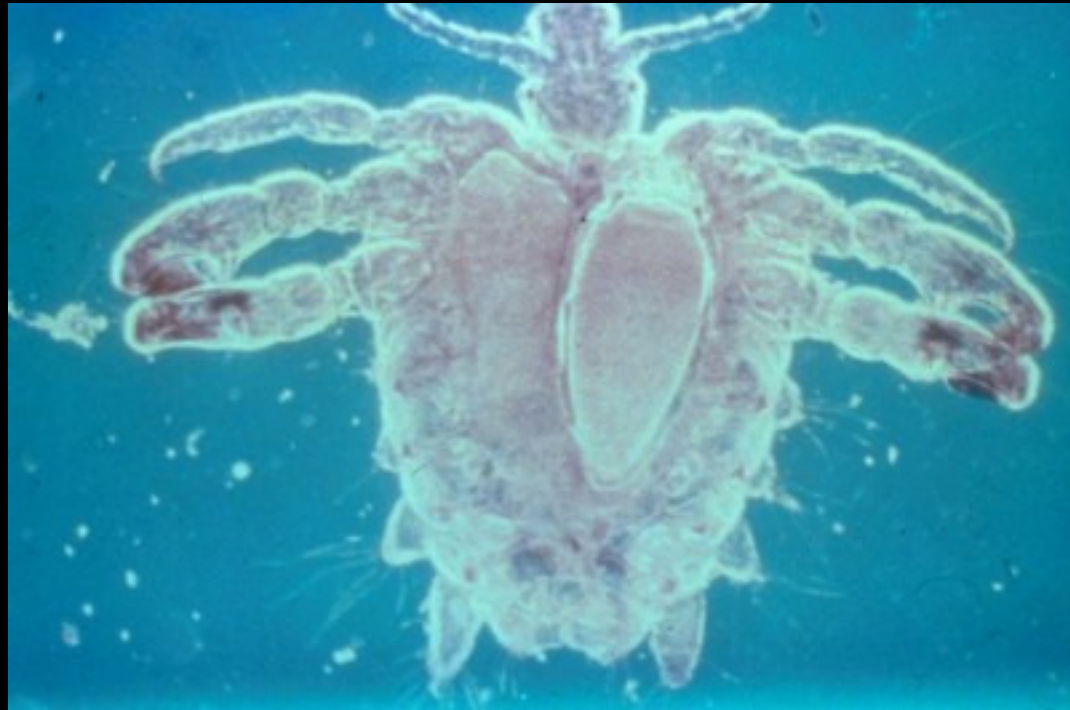

Female Crab Louse



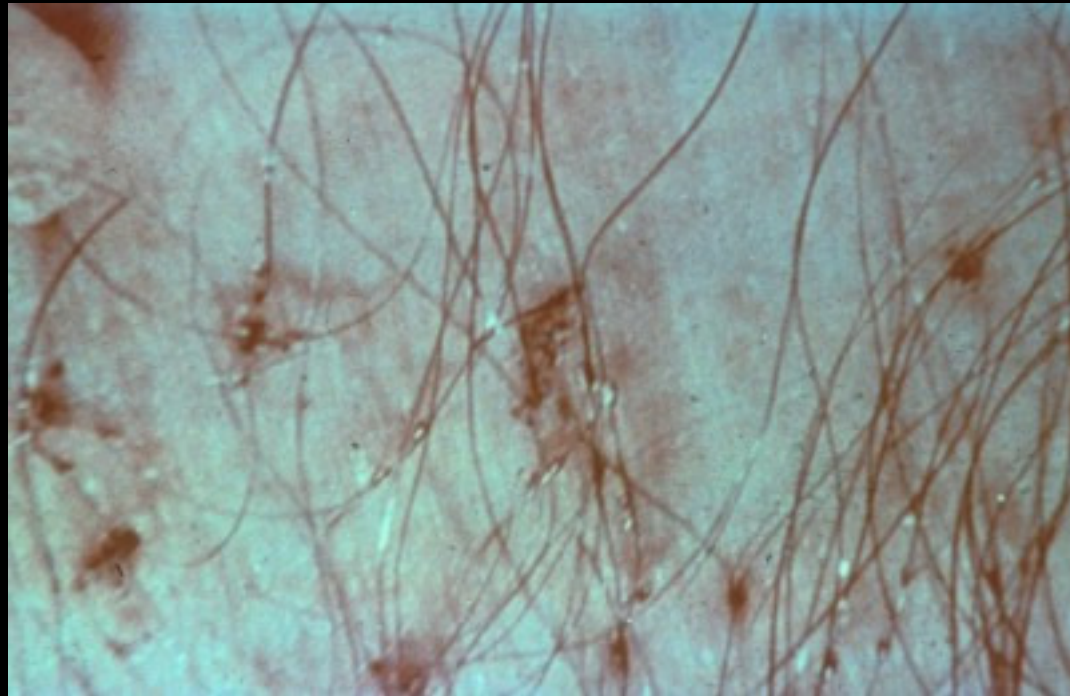

Lice in pubic area



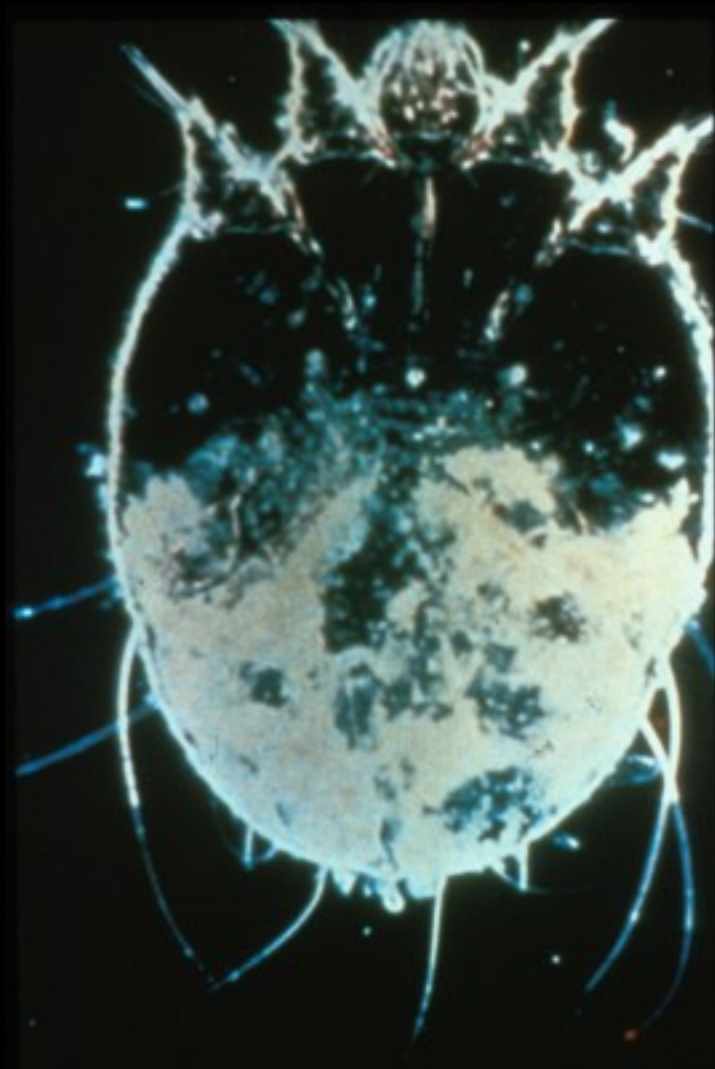

Scabies mite



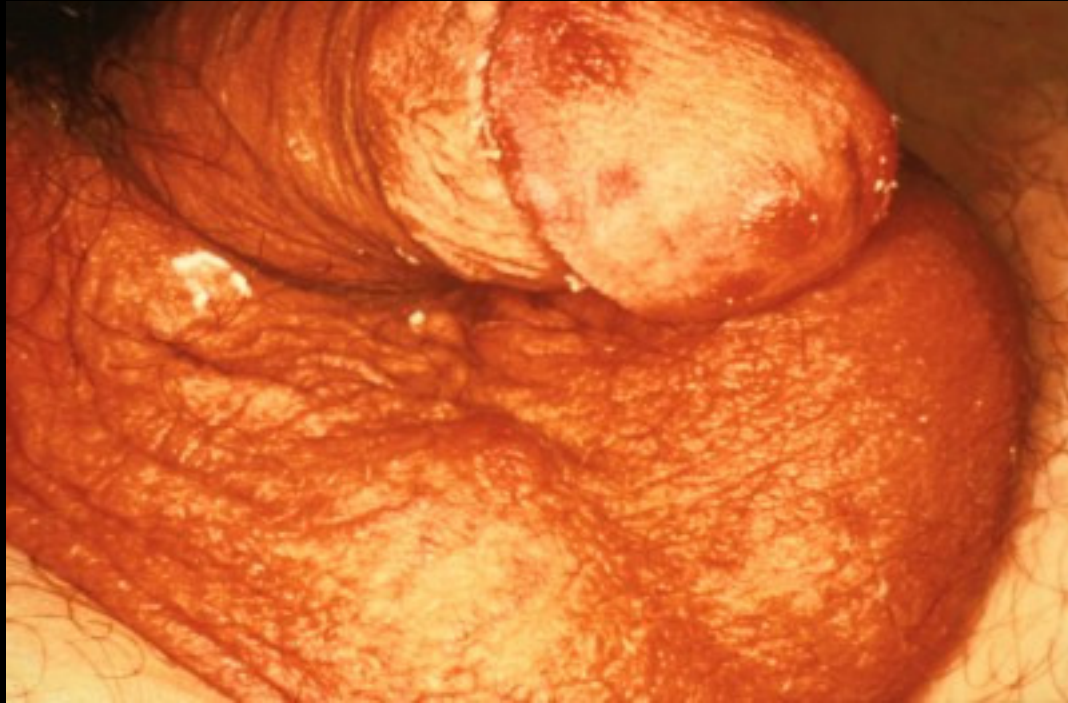

Scabies-Penis and scrotum